Europe PMC Funders Group Author Manuscript *Nat Rev Dis Primers*. Author manuscript; available in PMC 2016 June 08.

Published in final edited form as: *Nat Rev Dis Primers.*; 1: 15007. doi:10.1038/nrdp.2015.7.

Spina Bifida

Andrew J. Copp¹, N. Scott Adzick², Lyn S. Chitty³, Jack M. Fletcher⁴, Grayson N. Holmbeck⁵, and Gary M. Shaw⁶

¹Newlife Birth Defects Research Centre, UCL Institute of Child Health, London, UK

²Department of Surgery, Children's Hospital of Philadelphia, Philadelphia, PA, USA

³Genetics and Genomic Medicine, UCL Institute of Child Health, Great Ormond Street Hospital for Children and UCLH NHS Foundation Trusts, London, UK

⁴Department of Psychology, University of Houston, 8201 Cullen St., Houston, TX, USA

⁵Department of Psychology, Loyola University Chicago, Chicago, IL, USA

⁶Department of Pediatrics, Stanford University School of Medicine, Stanford, CA, USA

Abstract

Spina bifida is a birth defect in which the vertebral column is open (bifid), often with spinal cord involvement. Clinically most significant is myelomeningocele (MMC; open spina bifida) in which the spinal neural tube fails to close during embryonic development. The exposed neural tissue degenerates in utero, resulting in neurological deficit that varies with level of the lesion. Occurring in around 1 per 1000 births worldwide, MMC is one of the commonest congenital malformations, yet its causation is largely unknown. The genetic component of MMC is estimated at 60-70% but few genes have yet been identified, despite much information from mouse models. Non-genetic risk factors include reduced folate intake, maternal anticonvulsant therapy, diabetes mellitus and obesity. Primary prevention by peri-conceptional folic acid has been demonstrated in clinical trials, leading to food fortification programmes in many countries. Prenatal diagnosis is by ultrasound enabling termination of pregnancy. Individuals who survive to birth have their lesions closed surgically, with subsequent management of associated defects, including the Chiari II malformation, hydrocephalus, and urological and orthopaedic sequelae. Fetal surgical repair of MMC has been associated with improved early neurological outcome compared with postnatal operation. MMC affects quality of life during childhood, adolescence, and into adulthood, posing a challenge for individuals, families and society as a whole.

Spina bifida is a congenital malformation in which the spinal column is split (bifid) as a result of failed closure of the embryonic neural tube, during the fourth week post-fertilization. In its commonest and most severe form, myelomeningocele (MMC; also termed open spina bifida or spina bifida aperta), the spinal cord is open dorsally, forming a placode on the back of the fetus or newborn baby that frequently rests on a meningeal sac (then named spina bifida cystica 1). The vertebrae at the level of the lesion lack neural arches, and so are incomplete dorsally.

Individuals with MMC often exhibit motor and sensory neurological deficit below the level of the lesion. This may result in lower limb weakness or paralysis that hampers or prevents

walking, and lack of sensation that enhances the risk of pressure sores. Urinary and fecal incontinence occur frequently, as does hindbrain herniation (Chiari II malformation) and associated hydrocephalus which often requires shunting. Orthopedic abnormalities including talipes (club foot), contractures, hip dislocation, scoliosis and kyphosis are frequently observed. There is a strong correlation between the axial level of lesion and the degree of disability experienced by individuals with MMC. A 40-year follow-up of 117 children whose lesions were repaired in the UK during the 1960s and 1970s found only 17% survivors with lesions above the 11th thoracic vertebra (T11), whereas 61% were alive with lesions below the 3rd lumbar vertebra (L3) 2. Significantly fewer survivors were community walkers, and were free of pressure sores, in the 'above T11' group compared with the 'below L3' group.

The lifetime cost of a child born with MMC is estimated at over €500,000 (\$600,000), of which 37% comprises direct medical costs with the remainder being indirect costs including special educational and care-giver needs, and loss of employment potential 3. In view of these life-changing health and economic consequences of spina bifida, considerable effort has been invested in exploring the pathophysiological mechanisms, finding better ways to treat and manage the condition and its consequences, and progressing towards the ultimate goal of primary prevention. This article considers the main areas of progress to date, and looks forward to developments that may further enhance the outlook for people with spina bifida.

Epidemiology

Many epidemiological studies lump spina bifida together with the related defect anencephaly, and sometimes also with encephalocele, under the general term 'neural tube defects' (NTDs). Box 1 lists the pathological conditions that are usually considered to be NTDs. Birth prevalence of NTDs has varied considerably over past decades 4 and continues to show substantial differences between geographical locations. For example, the prevalence of NTDs in the USA and many European countries is estimated at 0.5-0.8/1000 births 5 whereas prevalence in some regions of China has been reported to be more than 20 times higher 6. Assuming an average prevalence of one NTD case per 1000 births, with a global population of 7 billion and birth rate of 20 per 1000 population, this generates a figure of 140,000 NTD cases per year worldwide. Regions of higher NTD prevalence have uniquely shown disproportionately higher frequencies of rarer subtypes such as craniorachischisis and iniencephaly 7. Further, within-country differences have been observed between racial and ethnic groups. For example, in the USA, Hispanics have higher spina bifida prevalence 8, and African-Americans have lower prevalence 9, compared with non-Hispanic whites. Prevalence differences in time and across geographic regions have been attributed to variations in ascertainment methods as well as to true differences in risk. Indeed, ascertainment of NTDs is challenging based on antenatal screening procedures that can lead to diagnosis and subsequent pregnancy termination. Omission of elective terminations clearly underestimates prevalence and may bias risk estimations in etiologic studies 10. EUROCAT, the European network of population-based registries for epidemiological surveillance of congenital anomalies, collects data on pregnancy terminations in addition to live and stillbirths, generating particularly comprehensive prevalence data for NTDs and

other malformations. For the period 2003-2007, EUROCAT estimated the prevalence (including chromosomally-related disorders) of 'spina bifida' and 'NTDs' at 0.51 and 0.94 respectively per 1000 births, stillbirths and pregnancy terminations 11.

It has long been known that both genetic and non-genetic factors contribute to NTDs. Heritability (the genetic component of risk) was estimated at 60-70% based on the relative proportions of individuals affected amongst siblings of index cases from prevalence surveys in the 1960s, in South Wales, Glasgow, and London 12. Fewer than 10% of NTD cases are syndromic, for example occurring in chromosomal disorders including trisomy 13 or 18, while the great majority are non-syndromic and exhibit a sporadic pattern of occurrence. Several lines of evidence support a multi-factorial causation model for non-syndromic NTDs, involving multiple genes and non-genetic factors 13. The recurrence risk for siblings of an index case is 2-5%, therefore representing a 20 to 50-fold increased risk compared with the general population prevalence of ~ 1 per 1000. Second- and third-degree relatives show lower recurrence risks than first-degree relatives, but still higher than unrelated individuals. For a particular woman, her empirical recurrence risk after an affected pregnancy is approximately 3%, rising to around 10% after two NTD pregnancies. In twins, the concordance for NTDs is higher amongst same-sex twin pairs (monozygotic and dizygotic) than opposite-sex twins (only dizygotic). The finding of a female excess among fetuses/infants with an encephaly, but not with spina bifida, has strongly suggested a sexrelated genetic or epigenetic relationship 14. Finally, the NTD prevalence differences between ethnic groups have been reported to persist in some cases after migration to other geographical locations 15. Hence, considerable evidence points to a major genetic component in spina bifida causation, raising the question of which genes are implicated (see Section II).

Considering non-genetic factors, diminished folate status is undoubtedly the best known factor influencing NTD risk (see Section II for further detail). Beyond folate, a number of other nutrients and nutrition-related factors have been linked with NTDs (Table 1). The association with maternal obesity is particularly notable, and has been consistently reported in studies from a variety of populations worldwide 16. Interestingly, these obesity-associated risks are stronger for spina bifida than for an encephaly 16–18 and may not be modified downward with folic acid use 19. For spina bifida, elevated risks have been consistently observed across studies in the range of 1.5 to 3-fold. In addition, severe obesity (body mass index > 35) has been associated with even larger risks indicative of a "dose-response" relationship linking obesity with spina bifida. Underlying mechanisms that have been suggested include aberrant glucose control, oxidative stress, and metabolic syndrome 18. Other non-genetic factors that have been linked with NTDs include exposure to a variety of environmental factors including pollutants and personal toxicants (Table 1). However, most of these factors have either not been consistently observed, were relatively infrequent in occurrence, or the associated magnitude in risk for the factor is not very large. Thus, such factors are unlikely to explain a substantive proportion of the population burden of NTDs 20.

Mechanisms and pathophysiology

The primary disorder in the pathogenesis of MMC is failed neural tube closure in the embryonic spinal region, which leads to prolonged exposure of the open neural tube to the amniotic fluid environment. Remarkably, the bifid neuroepithelium initially undergoes relatively normal neuronal differentiation, with development of spinal motor and sensory function even below the lesion level. As gestation progresses, however, the exposed spinal cord becomes haemorrhagic and neurons die as a result of toxicity of the amniotic fluid (Box 2). Axonal connections are interrupted, and function is lost 21. Hence, neurological disability in MMC is often considered a 'two-hit' process: failed neural tube closure followed by neurodegeneration *in utero*. This has encouraged attempts to cover the spina bifida lesion during fetal development, in order to arrest or prevent the neurodegeneration in cases where closure has failed (see Section IV).

Genetic factors

More than 200 genes are required for successful neural tube closure in mice, with new examples of essential genes being described on a regular basis 22. These genes belong to a wide range of molecular pathways 23 and the mutants display a variety of NTD phenotypes that mimics the range of human NTD variants. Exencephaly, the developmental precursor of anencephaly, is most commonly encountered after gene mutation in mice (over 150 genes), but open spina bifida is also observed in more than 40 mutant strains, and is the only NTD in several cases 22, 24. Sequencing of the coding regions of human orthologues for many of these genes has revealed rare missense (amino acid-altering) mutations in patients with NTDs, that are absent from unaffected individuals. In particular, variants of genes in the planar cell polarity pathway (PCP), a non-canonical Wnt signalling cascade, have proven to be associated with a variety of NTDs 25. This is particularly significant, since PCP gene mutations are potent causes of mouse NTDs, generating several phenotypes particularly the severe defect craniorachischisis 26. A second group of NTD-associated genes are those encoding enzymes of folate one-carbon metabolism (FOCM). Methylene tetrahydrofolate reductase (MTHFR) is an enzyme generating 5-methyltetrahydrofolate, essential for conversion of homocysteine to methionine. Its 677C>T variant, which results in the conversion of valine to alanine at codon 222, reduces the activity of this enzyme and the 677TT genotype, in either mother or fetus, particularly when folate status is low, can be a risk factor for NTDs in populations of non-Latin origin 27. In mice, knockout of the Mthfr gene does not generate NTDs 28, raising a question over the specificity of this genetic association with NTDs. In contrast, mutations in genes of the glycine cleavage system, which reduce the activity of two mitochondrial enzymes of FOCM (GLDC and AMT), are also found among NTD patients 29 and in this case loss of function of the mouse orthologues produces NTDs 29 (Pai et al, personal communication). Mitochondrial enzyme activity supplies 70% of the cell's one-carbon units for metabolism, as formate molecules, and it seems possible that genetic variants in this pathway may prove to be important risk factors for NTDs.

Non-genetic factors

Although a variety of environmental factors have been linked with NTDs (Table 1), only a few clues exist to the pathogenic mechanisms. Moreover, it seems likely that non-genetic factors mainly influence neural tube closure when combined with a predisposing genotype. The anticonvulsant valproic acid (VPA) increases risk of NTDs by ~10-fold when taken during the first trimester of pregnancy 30. Its potent histone deacetylase (HDAC) inhibitory activity may disturb the balance of protein acetylation and deacetylation, leading to neurulation failure 31. The causation of NTDs by the fungal product fumonisin was demonstrated in studies of an 'outbreak' of NTDs in South Texas, linked to fungal contamination of tortilla flour 32. The production of NTDs by fumonisin exposure in rodent embryos has identified sphingosine phosphate metabolism as a key target of the toxin, potentially compromising folate utilization 33. In maternal diabetes mellitus, which predisposes to a range of birth defects including NTDs, hyperglycemia is the immediate cause of NTDs although its pathogenic mechanism is poorly understood. One suggestion is disrupted expression of the *Pax3* gene 34 whose loss of function itself leads to mouse NTDs.

Embryonic pathogenesis of MMC

Two distinct phases of neural tube formation occur in higher vertebrates: primary (closure) and secondary (canalisation). In humans, primary neurulation is initiated at the boundary between future hindbrain and cervical spine on day 22 post-fertilization, from which level the neural tube 'zips up' bi-directionally into the hindbrain and down the spine. Closure initiates separately at the rostral extremity of the forebrain and zipping proceeds backwards from this site to meet the wave of forward closure from the hindbrain. Cranial closure is completed at the rostral neuropore on day 24 while spinal closure continues for a longer period, forming progressively lower levels of the neuraxis, until it finishes at the caudal (posterior) neuropore on day 26 35. This marks the completion of the spinal cord to the upper sacral level.

NTDs can result from failure of any part of this sequence of neurulation events and are typically open defects, owing to the arrest of closure prior to fusion of the neural folds in the dorsal midline (Figure 1A-C). The most severe spinal defect is craniorachischisis, in which closure fails to be initiated on day 22 in humans, yielding almost completely open brain and spine. Analysis of mice with mutations in PCP genes including Vangl2 have revealed a defect of late gastrulation. The process of convergent extension involves the intercalation of cells in the midline to lengthen and narrow the body axis but, when this fails in PCP mouse mutants, the body axis remains short and wide. The neural folds are spaced abnormally widely apart and are physically unable to initiate closure 36. If the embryo successfully initiates closure but fails subsequently in cranial neurulation, then anencephaly results. Failure of subsequent spinal neurulation generates open spina bifida lesions of varying size and axial level, depending on the stage at which the wave of 'zipping' closure arrests. For example, Zic2 mutant mice fail early in spinal neurulation, owing to lack of dorsolateral neural plate bending 37, and display a large spina bifida from thoracic level downwards. In contrast, spinal closure in the curly tail (Grhl3) mutant fails later, due to enhanced curvature of the body axis 38, producing a spina bifida confined to the lumbo-sacral region. It is not

yet clear whether human spina bifida of differing axial extents also result from distinct genetic causes, as in mice.

Pathogenesis of closed (skin-covered) spinal dysraphism

Secondary neurulation is responsible for forming the neural tube in the low sacral and coccygeal regions, following closure of the caudal neuropore (Figure 1D). The end of the embryo comprises the tail bud (also called the 'caudal cell mass') whose mesenchymal cell core progressively reorganises into longitudinal cell condensations. The most dorsal of these condensations undergoes 'canalisation', converting the solid neural precursor into a hollow, epithelial secondary neural tube 35, 39. There is no 'closure' component in secondary neural tube 35, 39. There is no 'closure' component in secondary neural tube at ('closed spinal dysraphism') are not open to the external environment, but skin-covered (Figure 1E, F). The principal defect appears to be failure of the neural and mesodermal tissues to become distinctly specified and separated spatially. Recent research has revealed a bipotential neuro-mesodermal precursor cell lineage within the tail bud 40, explaining why this separation is sometimes incomplete. The clinical observation that the distal spinal cord is often 'tethered' to surrounding tissues, in closed spinal dysraphism, can therefore be recognised as a disorder of secondary neurulation. However, the frequent and striking association of closed spinal dysraphism with intradural lipoma (Figure 1F) 41 is not well explained, and is yet to be reproduced in an animal model.

Postnatal pathogenesis

MMC is the main form of spina bifida associated with brain malformations and hydrocephalus. The main brain defects (Figure 2) involve the spectrum of anomalies related to the Chiari II malformation of the hindbrain in about 90% of cases 42. This is associated with a cerebellum of normal size developing in a small posterior fossa, so that the cerebellum herniates downward through the foramen magnum 43. Quantitative studies show a reorganization of the cerebellum, in which the anterior part is larger, the posterior-inferior regions are smaller, and there is no difference in the corpus medullare (cerebellar white matter) 44. Cerebellar volume reduction is more associated with thoracic level spinal lesions than lumbar or sacral lesions, but both are reduced relative to controls 45. In addition, about 65% of cases exhibit distortion of the midbrain, often marked by tectal beaking, in which the colliculi fuse into a single 'beak' pointing posteriorly and invaginating into cerebellum. The medulla is elongated and kinked at the spino-medullary junction in about 70% of cases 42.

The basal ganglia and related subcortical structures are visibly normal on radiological review 46. On quantitative macrostructural assessment, the hippocampus, but not the amygdala, is reduced in volume 47, and the putamen is enlarged. About a third to half of children with MMC have hypogenesis (under-development) of the corpus callosum involving either the splenium and posterior body or the rostrum 42. These anomalies suggest that the disruption of neural migration associated with MMC is prolonged into the second trimester, since the corpus callosum develops from 8-20 weeks prenatally 48. Quantitative studies of the corpus callosum show marked volume and integrity differences, especially posteriorly in cases with hypogenesis or severe hypoplasia 49. Reduced integrity has also been shown in the genu, but not in the anterior commissure 50. There is recent evidence that corpus callosal defects can also be associated with closed spinal dysraphism 51.

Secondary consequences of MMC include hydrocephalus which results primarily from obstruction of cerebrospinal fluid (CSF) flow at the level of the fourth ventricle, with other contributing factors including aqueductal stenosis, venous hemodynamics and ependymal denudation. Cortical reorganization occurs around the area of ventricular dilatation. On quantitative studies, the frontal regions are enlarged and there is a reduction in the volume of posterior cortical regions 52. Hydrocephalus stretches the white matter, which is most apparent in the thinned (hypoplastic) appearance of the corpus callosum 53. Diffusion tensor imaging of white matter structures shows that the integrity of the long association fiber tracts connecting posterior and anterior brain regions are consistently reduced relative to controls 54, 55. Using the midbrain as a seed point, Williams et al 56 showed greater reduction in posterior white matter integrity than frontal pathways, especially in association with tectal beaking.

Hydrocephalus exerts primarily a linear effect on cognitive and motor outcomes, reflecting the severity of white matter impairment 57. Deviations from normative standards for volumes of frontal versus posterior regions are associated with reductions in IQ and fine motor dexterity 58. The specific contributions of the Chiari II malformation may be underestimated as factors in cognitive and motoric outcome. Chiari II is associated with eye movement difficulties as well as problems with the precision and timing of motor movements and rhythmicity 59. Attention deficit is common in MMC, reflecting problems with posterior attention systems involving orienting and arousal mediated by the midbrain, with tectal anomalies directly correlated with the severity of difficulties with stimulus control 60. In contrast, motor functions such as procedural learning and attention functions involving sustained attention and persistence are relatively preserved, possibly reflecting less impairment in the frontal-striatal regions and basal ganglia 59. The corpus callosum anomalies are associated with reduced interhemispheric communication and more general difficulties integrating information in language, reading, and social domains 61.

These neurocognitive difficulties can be observed as early as 6 months of age 62, reflecting domain general deficits in timing, attention, and movement that affect the development of people with MMC across the life time. They lead to difficulties in learning to construct and assimilate information (assembled processing) which contrast with relative strengths in associative and procedural learning (associative processing) that occur within outcome domains (Figure 3) 63.

Intellectual disability is relatively infrequent, affecting perhaps 20-25% of people with MMC and often after complications of hydrocephalus. In US samples, Hispanic individuals have shown a greater frequency of impaired cognitive outcome, which correlates with a specific association of more frequent upper level MMC defects and growing up in poverty 45. The characteristic cognitive strengths and weaknesses associated with MMC are highly variable and poorly reflected by IQ scores. The strengths reflect preservation of associative processing and include procedural learning, word reading, vocabulary and the form of language, persistence, and social activation. These contrast with weaknesses in motor adaptability, language comprehension and pragmatics, and hypersociality. Sources of variability are the severity of the malformations and hydrocephalus, the treatment of hydrocephalus because of shunt obstruction and infection, and environmental factors

involving socioeconomic status 63. Cognitive and motor outcomes are directly related to spinal lesion level, which reflects the association of more severe brain dysmorphology with higher level defects.

Diagnosis, screening and prevention

Biochemical diagnosis and screening

Prenatal diagnosis first became possible in the early 1970s, with the finding of an elevated concentration of alphafetoprotein (AFP) in amniotic fluid samples from pregnancies with anencephaly or MMC 64, 65. Subsequently, assay of acetylcholinesterase in amniotic fluid was also shown to be diagnostic 66. While AFP measurement on amniotic fluid samples may be useful for high risk cases, the 1% chance of miscarriage following amniocentesis limited its more general application. The finding of elevated AFP concentrations in maternal serum samples in MMC 67 greatly enhanced the utility of AFP measurements and formed the basis of subsequent population screening approaches 68. However, with the increasing use of routine second trimester anomaly scanning, biochemical screening for MMC is becoming redundant as ultrasound offers greater sensitivity and specificity. The main indication for biochemical screening now is maternal obesity where it impairs detailed ultrasound examination of the fetal anatomy.

Sonographic diagnosis

In parallel with the development of AFP diagnosis, the 1970s also saw improvements in ultrasound that led to non-invasive diagnosis of MMC and other NTDs 69. Today, the fetal spine can be examined by ultrasonography in the sagittal, axial and coronal planes from late first trimester onwards, providing the principal and most accurate mode of prenatal diagnosis. For reliable detection of MMC, detailed systematic examination is required in all three planes along the entire length of the spine, from cervical to sacral. This degree of careful examination can detect the majority of cases of MMC, whereas skin-covered (closed) lesions are rarely identified *in utero*. Figure 4 shows views of the normal spine juxtaposed with MMC to demonstrate the sonographic findings. The spinal lesion is most readily identified when examined in the sagittal plane (Figure 4A, B), particularly if associated with a meningocele or MMC when the cystic extension is often visible from the posterior aspect of the spine (Figure 4C, D). The presence of neural tissue within the sac can often be seen, although ultrasound cannot reliably exclude the presence of neural tissue. Varying degrees of distortion of the spine, from virtually none to severe kyphoscoliosis, can also be seen in association with spina bifida.

Several cranial features are associated with spina bifida including a disproportionately small biparietal diameter for gestational age 70 and varying degrees of ventriculomegaly, which may occur in almost all fetuses by the third trimester but is present in up to 70% of cases in the second trimester 71. In the late 1980s, the 'lemon' and 'banana' signs (Figure 4E-H) were described 72. These cranial signs have been a significant aid to prenatal diagnosis, since the head is examined routinely in all fetuses in the second trimester, whereas detailed spinal examination may be compromised by fetal position or other technical factors such as maternal habitus. However, recognition of the cranial signs should be an indication to ensure

that detailed examination of the spine is undertaken and, in many units, may result in tertiary referral. Subsequent to the recognition of these cranial signs, routine second trimester ultrasound now detects around 90-98% of fetuses with MMC in countries offering routine second trimester anomaly scanning (Table 2) 73. Whilst studies reporting detection rates using routine ultrasound scanning are now more than ten years old, and obesity is increasingly common in the obstetric population, ultrasound technology has improved significantly and there is no doubt that routine fetal anomaly scanning will continue to have a significant impact on the prenatal detection of neural tube defects, as previously 74. In the UK National Ultrasound Screening Programme the minimum standard for the detection of this anomaly following routine second trimester anomaly scanning is 90% (UK National Screening Committee; http://www.fetalanomaly.screening.nhs.uk/standards).

The lemon sign refers to a loss of the convex outward shape of the frontal bones with mild flattening (Figure 4E, F), and is present in virtually all fetuses with MMC between 16 and 24 weeks' gestation. It is less reliable after 24 weeks, when present in only 30–50% of cases (Table 3) 75–78. The banana sign refers to the shape of the cerebellum (Figure 4G, H) and is thought to be due to tethering of the spine with downward traction on the cerebellum (the Chiari II malformation). It can be detected from 14 weeks onwards 79. Cerebellar abnormalities are present in 95% of fetuses irrespective of gestation. However, the cerebellar abnormality seen most commonly before 24 weeks' gestation is the banana sign (72%) whereas in later pregnancy the cerebellum is more often absent from view (81%) (Table 3) 80.

Following the identification of spina bifida, detailed examination of the fetus is performed to look for other signs which may indicate an associated chromosomal or genetic syndrome, and to seek evidence of neurological damage, such as talipes or a dilated renal tract. Karyotyping is offered when other abnormalities are detected, or when other risk factors may suggest an associated chromosomal abnormality (e.g. advanced maternal age) 78, 81. Prediction of spinal level of the lesion, with its prognostic significance, would be advantageous, and one study using 3-D ultrasound has reported an accurate sonographic estimation of the defect level to within one spinal segment in 86% of cases 82. However, anatomical level may not correspond to functional level, and ultrasound was not found to be predictive for postnatal mobility or intellectual function 83.

Prevention

The prevention of NTDs by folic acid has been heralded as a modern public health success 84. Nearly 40 years ago, Smithells and colleagues found that diets and postpartum blood levels of women who had a pregnancy affected by NTD were mildly deficient for selected micronutrients, including folate 85. A folate-containing multi-vitamin supplement reduced the risk of NTD recurrence in women with a previously affected pregnancy 86. Subsequently, the MRC randomized clinical trial of NTD recurrence 87, a randomised trial of NTD first occurrence 88, and a number of observational epidemiological studies, all provided evidence that folic acid supplements can prevent many NTD-affected pregnancies. Now, 'high risk' women, with a previous history of a NTD-affected pregnancy, are

recommended to take 4 mg folic acid while planning a pregnancy, whereas those at low risk are advised to take 0.4 mg 84.

Concerns about the effectiveness of voluntary folate supplementation have led to folic acid fortification of staple foods and other policy promotions of folic acid in many countries. Mandatory folic acid fortification of cereal grain products in the USA began in January 1998, and has been associated with a reduction in prevalence of NTDs of approximately 25% 89. Implementation of mandatory fortification programs elsewhere, as in Chile 90, Costa Rica 91, Canada 92, South Africa 93 and Saudi Arabia 94 has been associated with similar or even greater reductions (e.g. >50%) in NTD prevalence, particularly spina bifida, whereas Brazil 95 and Peru 96 did not report a reduced NTD prevalence after fortification programmes. The relative amount of reduction in prevalence appears roughly correlated with the magnitude of the initial prevalence of NTDs. Some countries have also observed reductions in NTD prevalence after implementing programs of voluntary folic acid supplement use or fortification 97. Considerable discussion remains around establishing national mandatory fortification programs in other countries, for example throughout Europe. Some scientists have questioned whether these programs have gone far enough in reaching susceptible pregnancies 98 while others have expressed the need to balance the benefits of NTD prevention with possible risks for other parts of the population 99, 100.

The underlying mechanisms by which folic acid facilitates NTD risk reduction remain unexplained 84. Also unknown is why a substantial proportion of women who take folic acid supplements in the periconceptional period still experience NTD-affected pregancies. Recent investigations have explored genetic variation in folate transport and metabolism 101–103 and the role of autoantibodies against the folate receptor, which are a possible cause of maternal immunological response hampering folate uptake 104. The small molecule inositol which is essential for a number of intracellular signaling pathways and is a building block for membrane phospholipids, can prevent mouse NTDs that do not respond to folic acid 105. Encouraging preliminary results with inositol supplements have emerged in humans 106, but need to be verified by clinical trial.

Management

The management of MMC traditionally involves surgery within 48 h of birth. The child's back is closed to minimize the risk of ascending infection that can result in meningitis. However, an earlier intervention involving fetal surgery has now been implemented in a number of centres, with promising results.

Postnatal surgery and management

Neonates with spina bifida are best managed following baseline imaging studies of the central nervous system, and subsequent serial head measurements to assess the velocity of head growth and the need for shunting. Virtually all neonates with thoracic level lesions need a ventriculo-peritoneal shunt, whereas around 85% of patients with a lumbar level lesion, and about 70% with a sacral lesion, require shunting 107, Over the last five years, endoscopic third ventriculostomy with choroid plexus coagulation has become an alternative treatment for hydrocephalus associated with spina bifida, in highly selected cases 108.

Radiologic evidence of the Chiari II malformation is present in most individuals, and clinically symptomatic hindbrain herniation may affect up to 30% of cases. This manifests as apnea, swallowing difficulties, and stridor in a newborn baby, or headache, quadriparesis, scoliosis, and balance/coordination issues in an older child. In severe cases, posterior fossa decompression surgery is indicated 109.

Orthopedic deformities are usually treated shortly after birth, with long-term follow-up. Patients are also monitored by ultrasonography and urodynamic studies to detect urological complications resulting from abnormal neurological bladder function. These include urinary retention with overflow and ureteric reflux which can lead to recurrent urinary tract infections and ultimately deterioration of renal function. Bladder and urinary tract management often includes a combination of clean intermittent catheterization, pharmacological agents, and surgery 110. Bowel function is not an issue in neonates, but older children require bowel management including the use of suppositories, enemas or laxatives 111, and the use of antegrade colonic enemas 112.

Medical management of individuals with spina bifida is best provided through regular assessments by a multidisciplinary team, directed by a physician with training in the care of children with spina bifida, and including a coordinator with responsibility for patient followup. Additional team members include a nurse specializing in the care of children with multiple handicaps, a pediatric neurosurgeon, urologist, and orthopedic surgeon, a physical therapist, and a social worker. Other subspecialists, for example a psychologist, may become involved if required in individual cases. Communication is vital between the multidisciplinary team members, and with the patient's primary physician, who provides routine medical care including immunizations and continuing emotional support for the family. Additional issues that may need to be addressed by the team include neurobehavioral development (see Section V), mobility and means of locomotion, weight maintenance, skin care, and the avoidance of latex sensitization.

Fetal surgery

The rationale for fetal surgery 113 is that damage to the exposed spinal cord is progressive during gestation (see Box 2 and Section II): hence early repair of the lesion, *in utero*, may prevent continuing damage and improve clinical outcome. Additionally, spina bifida repair arrests the leak of CSF from the lesion, enabling reversal or resolution of hindbrain herniation 114–116.

Pregnant mothers with a diagnosis of MMC, who consider *in utero* surgery, undergo extensive prenatal testing. This includes: obstetric evaluation; screening for genetic or chromosomal syndromes (see Section III); ultrasonography to assess lower extremity function, identify club foot anomalies and estimate the spinal level of the defect by localizing vertebral arch defects; fetal echocardiography; and ultrafast MRI to assess the presence or absence of hindbrain herniation, hydrocephalus, and any other brain abnormalities 117.

The intraoperative and postoperative management algorithm for fetal MMC surgery 118 involves maternal laparotomy followed by hysterotomy using a uterine stapling device, after

which the fetus is positioned with the spinal lesion visible through the uterine wound (Figure 5). The fetal heart is monitored by intraoperative echocardiography 119. The cystic membrane of the MMC is excised and the attachments of the meninges to the skin and soft tissues are freed. If possible, native dura is closed over the neural placode as a first layer, followed by creation and midline closure of paraspinal myofascial flaps. Skin flaps are widely mobilized and closed to complete the repair although, when the skin cannot be closed primarily, an acellular human dermis graft is used to complete the closure.

Successful in utero spina bifida repair was first reported in 1998 120, 121, and clinical experience grew rapidly thereafter, with promising results 114, 115. In 2003, as the fetal surgery approach was becoming increasingly widespread, but without compelling proof of safety or efficacy, a prospective randomized clinical trial was initiated. The objective of the National Institutes of Health (NIH)-supported Management of Myelomeningocele Study (MOMS) was to evaluate whether intrauterine repair of MMC between 19 and 25 weeks gestation improved outcomes compared with standard, postnatal neurosurgical repair 118. Standardization of patient inclusion and exclusion criteria, and all prenatal and postnatal patient care protocols, was established at the three participating clinical centers: The Children's Hospital of Philadelphia, Vanderbilt University, and the University of California, San Francisco. MOMS involved two primary outcomes: first, a composite of fetal or neonatal death or the need for ventriculoperitoneal shunt placement by the age of 12 months and, second, an assessment of mental development and motor function at 30 months of age. A variety of secondary neonatal and maternal outcome measures were also examined such as complications of premature birth. During the study, the investigators were blinded to the results: follow-up evaluation of the children and mothers was performed by an independent medical team of pediatricians and psychologists appointed and supervised by the Data Study and Coordinating Center at George Washington University.

In December 2010, enrollment was stopped by the Data Safety and Monitoring Board because of the efficacy of fetal surgery after recruitment and randomization of 183 of a planned sample of 200 patients. Confirming the earlier, non-randomized results of patients who underwent fetal MMC repair, the MOMS trial showed a significant reduction of ventriculoperitoneal shunt placement at one year of age following fetal surgery (prenatal group: 40%; postnatal group: 82%). The trial also demonstrated an improvement in overall neuromotor function at 30 months of age by a variety of measures including the finding that 42% in the fetal surgery group were walking independently compared with only 21% in the postnatal surgery group. This was despite the fact that on average, the prenatal surgery group contained higher and more severe MMC lesions than the postnatal group. Hindbrain herniation was also significantly reversed in the fetal surgery group compared with the postnatal surgery group. On the negative side, fetal surgery was associated with significant risks related to premature birth (average gestational age at delivery in the fetal surgery group was 34.1 weeks gestation compared with 37.3 weeks in the postnatal surgery group). Moreover, about 25% of mothers in the fetal surgery group demonstrated evidence of thinning of the uterine wound at the time of cesarean delivery, and 10% showed partial (9%) or complete (1%) tissue edge separation at the hysterotomy site, although none had a hysterotomy rupture.

A mother carrying a fetus with MMC, at less than 24 weeks gestation now has three choices: termination of pregnancy, continuation of the pregnancy with near-term cesarean section and postnatal repair, or prenatal surgery if she satisfies the criteria for this procedure (Box 3). A study that used MOMS data and a financial model showed health care savings of \$2,066,778 for every 100 cases of fetal spina bifida repair performed 122. Long-term follow-up is crucial to assess the durability of the initial benefits, and the NIH has funded a study of the MOMS trial patients at 6-10 years of age. The clinical experience with fetal MMC repair during the past 3 years, since the MOMS trial, has shown comparable results 123. Institutional guidelines have been established for fetal MMC repair and, for patient safety and optimal outcome, fetal MMC surgery should be limited to high-volume fetal surgery centers with a committed multidisciplinary team of experts following a standardized patient care protocol 124. A data registry to collate the outcomes for patients who undergo fetal MMC repair has been established by the North American Fetal Therapy Network (www.NAFTNet.org).

Quality of Life

MMC has a pervasive impact on the physical, neurocognitive, psychological and social functioning of affected individuals 125–127.

Health-related quality of life (HRQOL)

Children and adolescents with spina bifida have a reduced HRQOL compared with individuals without spina bifida and those with other chronic health conditions. These differences tend to be stable across age groups, sex, geographical location and time 128, 129. Although measures of spina bifida severity such as lesion level, continence status and outcomes of various surgical procedures tend not to be associated with HRQOL 129, 130, other factors are significantly associated, particularly the presence of shunted hydrocephalus and lack of mobility 131, 132. Other robust predictors of HRQOL effects include social class, pain levels, parenting stress, and other family factors 129, 133.

Psychosocial adjustment

During late childhood, people with spina bifida tend to exhibit higher levels of depressive symptoms and lower levels of self-concept than unaffected individuals 134–136. Children with spina bifida also exhibit social difficulties: they tend to be socially immature and passive, have fewer friends, be less likely to have social contacts outside of school, and to date less during adolescence 134, 137, 138. Most of these difficulties appear to be maintained into young adulthood 135. During childhood and adolescence, individuals with spina bifida also tend to be more dependent on adults for guidance, less likely to exhibit behavioral autonomy at home and intrinsic motivation at school, and less likely to express their own viewpoints during observed family interactions 134, 139–141.

Family functioning

Research on families of children and adolescents with spina bifida 142 support a resiliencedisruption view of family functioning 143. Although the presence of a child with spina bifida may disrupt normative family functioning, many families nevertheless adapt to such

disruption and exhibit considerable resilience, exhibiting levels of family conflict similar to those with typically developing children. Between 10% and 15% of families containing children with spina bifida exhibit clinical levels of 'family dysfunction' 144, 145, but these rates are lower than the 35% dysfunctionality found amongst families of children with cerebral palsy 145. Families of children and adolescents with spina bifida from backgrounds of lower socioeconomic status are at particular risk for lower levels of family cohesion, supporting a cumulative risk view of such families 146.

Although findings are mixed with respect to marital functioning among parents of children with spina bifida 147–149, the quality of the marital relationship prior to the birth of the affected child is an important predictor of subsequent family adjustment. A meta-analysis of 15 studies 150 found medium to large negative effects for the impact of spina bifida on parents' psychological adjustment, with somewhat larger effect sizes for mothers (d = 0.73) than for fathers (d = 0.54), as well as negative effects on parental stress levels and parenting quality 141, 151. Such parents feel less satisfied and competent as parents, feel more isolated, are less adaptable to change, and hold less optimistic views about the future than comparison parents 148, 152, 153. Parents who are single, older, socially isolated, from an ethnic minority or a low socioeconomic background are at particularly high risk of such outcomes 146, 154. Siblings of children with spina bifida are better adjusted when they are from families with more positive attitudes toward spina bifida, greater family satisfaction, and lower levels of sibling conflict 155.

Adult outcomes

The mortality rate among young people with spina bifida is roughly 1% per year from age 5 to 30, with the rate being highest among those with the highest level lesions 156, 157. Among survivors, the quality of individuals' health tends to decline from adolescence to young adulthood, presumably due to difficulties in navigating the transition to adult health care 158–160. Regarding psychosocial adjustment, emerging adults with spina bifida, like their younger counterparts, are at risk of depressive symptoms and anxiety 132, 161, but they are less likely to engage in risky behaviors such as alcohol use and multiple sexual partners, possibly due to their lower rates of social integration 162. Regarding educational and vocational outcomes, 41-56% of young adults with spina bifida go to college compared with 66% of typically developing young people 131, 156, 163, 164. Moreover, recent studies report that only 36-48% of individuals with spina bifida are in full- or part-time employment 131, 159, 164–166, significantly lower than the rates in typically developing young people (e.g. 75%; 163, 164, 167) and in those with other chronic conditions (e.g. 68-78% in asthma or cancer; 159, 168). Moreover, half of those with spina bifida who work have part-time positions and, thus, their annual salary is below the national average 131.

With respect to relationship quality, 43-77% of individuals with spina bifida live with their parents 131, 156. Half (52-68%) have had a romantic relationship 131, although this rate is lower than in typically developing young adults 164, 169. The lowest level of life satisfaction is in the areas of romantic relationships, employment, and financial independence 131. Parents of young people with spina bifida are less likely to discuss issues of sexuality with their offspring 137, 170, and most affected individuals had an inadequate

level of knowledge in this area 171. The high rate of obesity in this population (i.e., rates tend to be over 40%; 172), coupled with their continence issues, likely undermine young adults' efforts to have romantic relationships 172, 173. Moreover, participation in leisure and recreational activities tends to be low, with over 50% failing to participate at all 174. The commonest barriers are lack of motivation, lack of information, and time constraints 174. Younger individuals and those without shunts tend to participate more than older and more impaired individuals 175.

More generally, the best predictors of successful navigation of young adult milestones appear to be condition-related (i.e. absence of hydrocephalus and good mobility 131), neuropsychological (e.g. executive functioning 164), personality-based (e.g. intrinsic motivation 164), familial (e.g. socioeconomic status, parental intrusiveness 164), and logistical (e.g. transportation, accessibility 176). Other factors include financial concerns including lack of health insurance 177, lack of job training and vocational rehabilitation services, employment discrimination, stigmas related to physical appearance, and a lack of autonomy-related socialization during early childhood 173, 178, 179.

Outlook

Spina bifida impacts individuals, their families, medical science and society in a variety of ways. Looking forward, it is exciting to discern a number of areas in which our understanding of this multifaceted condition is likely to advance in the coming years, both enhancing our ability to promote primary prevention, and improving the lives of individuals who have spina bifida.

Genetic basis

Unravelling the causation of spina bifida, like many other diseases, will be enhanced by the application of recently-developed high throughput genomic and epigenomic technologies. Exome sequencing is already being applied on a small scale 180 but, even if causal genetic variants are identified in individuals or families with spina bifida, many are likely to be 'private' and not relevant to spina bifida causation in general. Moreover, genetic risk may be imparted by non-coding DNA variants (e.g. enhancer polymorphisms) and specific epigenetic signatures 181, 182, neither of which is detected by exome sequencing. What is needed is a more broad-based approach to the unbiased identification of genomic or epigenomic alterations within groups of individuals with spina bifida (and other NTDs) compared with unaffected controls. An international collaborative approach will be required for this type of study 182. With continued cost reductions and increase in speed of high throughput technologies, the application of more comprehensive and integrated 'omics' methodologies, including protein and metabolite detection and quantitation, seem likely to be implemented in the coming years 183.

Preventive action of folic acid

The mechanism by which folic acid prevents spina bifida and other NTDs remains unclear, and experimental studies will be aimed at elucidating this important aspect of primary prevention. Exogenous folic acid may enhance embryonic cell proliferation through

stimulation of pyrimidine and purine synthesis, and the finding of disordered embryonic cell proliferation in several mouse NTD models 184 supports such a role. In addition, folic acid may enhance the methylation of key macromolecules including DNA, which can affect embryonic gene expression, thereby contributing to the epigenetic regulation of early nervous system development 181, 182. A further possibility is that folic acid could in some cases be detrimental for neural tube closure, worsening fetal outcome and leading to miscarriage 185. Such a detrimental effect, termed 'terathanasia', could in principle account for a reduced NTD prevalence in later pregnancy. Indeed, multi-generational treatment with high dose folic acid increased the frequency of NTDs in two genetic mouse strains 186, whereas NTD frequency in another strain was reduced by folic acid administration and increased by dietary folate deficiency 187, consistent with true primary prevention. Once we are able to identify specific sub-groups of human spina bifida, for example from their genetic risk factors, then it may be possible to determine whether folic acid supplementation interacts heterogeneously with spina bifida in humans, as in mice.

Primary prevention

Finding ways to prevent more cases of spina bifida is a priority for future research and public health implementation. Folic acid food fortification will be extended to countries where this is not currently practised 98. Moreover, several adjunct or alternative supplementation strategies are under active consideration. Supplements containing vitamin B12, a co-factor in folate one-carbon metabolism, may further reduce the frequency of NTDs 188. In addition, some NTDs may fail to respond to exogenous folic acid owing to defects in the intervening metabolic enzymes required to transfer one-carbon units to key downstream metabolites. In this case supplementation with alternative folates, such as 5methyl tetrahydrofolate 189, or with key downstream molecules such as nucleotide precursors 190, may enhance primary prevention. Apparent 'folate non-responsiveness' is increasingly observed, as women continue to experience spina bifida-affected pregnancies despite taking folic acid supplements. This likely reflects an embryonic defect that cannot be 'corrected' by altering folate one-carbon metabolism, and quite different preventive strategies may be required. Prominent amongst these is the use of inositol, which can prevent NTDs in a mouse strain that is folate non-responsive 105 and has proven well tolerated and associated with normal fetal outcomes in a group of women at high risk of spina bifida 106. A pilot randomized clinical trial of inositol, alongside folic acid supplementation, is underway in the UK.

Fetal surgery with stem cells

Building on the success of the MOMs clinical trial (Section III), studies are beginning to evaluate the effect of introducing stem cells into the open spinal cord at operation. If stem cells are able to differentiate into neurons or glia, to replace damaged cells or those that have died within the lesion, then neurological function might be enhanced after birth. To date, these studies have transplanted stem cells into rat fetuses with MMC, induced by maternal administration of retinoic acid, and into sheep fetuses with artificially created MMC. Mesenchymal stem cells (MSCs), neural stem cells (NSCs) and skin-derived induced pluripotent stem cells (iPSCs) treated to enhance neural crest cell differentiation, were all shown to survive for variable periods after transplantation 191–193. Importantly,

biodegradable tissue scaffolds have been successfully inserted at fetal operation, enabling cells to be seeded and established on the scaffold prior to transplant 193. On the other hand, the goal of using autologous (i.e. host-derived) amniotic fluid stem cells (AFSCs) for transplantation, in order to minimise the risk of graft rejection, may prove problematic as AFSCs from human fetuses with spina bifida fail to deposit collagen type I, and show reduced collagen-related gene expression compared with AFSCs from normal fetuses 194. A further stem cell-related advance has been the demonstration that autologous bone marrowderived stem cells can be used, together with a tissue scaffold, to enable bladder tissue engineering, as a possible replacement for the surgical procedure of enterocystoplasty, in which bowel wall is used to reconstruct the bladder: a procedure commonly performed in children with MMC. As with all new stem cell-related therapies, a great deal of work will be needed, both *in vitro* and in animal models, to develop optimum protocols for both efficacy and safety, before stem cell transplants can be considered in human fetuses. Furthermore, to maximise effectiveness of any potential in-utero treatment early sonographic diagnosis will be needed, and will require development of routine sonographic screening programmes delivered around 12 weeks gestation.

Psychosocial developments and interventions

Several domains in the lives of individuals with spina bifida need further research. This is exemplified by the current lack of family-based interventions for families of young people with spina bifida 142, in contrast to the extensive literature in this area for other chronic physical conditions (e.g. type 1 diabetes). Although few randomized clinical trials (RCTs) have been reported in any of the salient psychosocial domains (e.g. quality of life, social skills, independent decision making, depressive symptoms), a recent study found that goals management training reduced anxiety and psychological distress in a small randomized study of adults with spina bifida 195. A manualized summer camp-based intervention has also been developed that targets independence and social skills among children, adolescents, and young adults with spina bifida. The intervention included: collaborative (i.e. parent and camper) goal identification, group sessions consisting of psycho-education and the acquisition of cognitive tools, and goal monitoring by camp counselors. Goals for each camper included a medically-related goal (e.g. catheterizing independently) and a social goal (e.g. making a new friend during camp). Statistically significant gains occurred in individualized goals and in the independent management of spina bifida-related responsibilities, with medium effect sizes 196. Such gains were maintained at 1 month follow-up, and the findings have been replicated with larger effect sizes 197. Progress towards objective evaluation of such interventions could significantly improve the lives of individuals with spina bifida.

Acknowledgements

Funding sources: Wellcome Trust (grant 087525 to AJC), *Eunice Kennedy Shriver* National Institute of Child Health and Human Development (grants U10 HD041666 to NSA, and P01 HD35946 to JMF), National Institute of Child Health and Human Development (grant R01-HD048629 to GH) and the March of Dimes (grant 12-FY13-271 to GH). Images of human embryonic material are provided by the Joint MRC/Wellcome Trust Human Developmental Biology Resource (www.hdbr.org; grant 099175).

References

- 1. Meuli M, et al. The spinal cord lesion in human fetuses with myelomeningocele: Implications for fetal surgery. J Pediatr Surg. 1997; 32:448–452. *The first report to describe the detailed structure of myelomeningocele lesions in human fetuses and to provide evidence of progressive damage to the exposed (open) spinal cord; the prenatal approach to repair of myelomeningocele has been based on this evidence.* [PubMed: 9094015]
- 2. Oakeshott P, Hunt GM, Poulton A, Reid F. Open spina bifida: birth findings predict long-term outcome. Arch Dis Child. 2012; 97:474–476. *This 40 -year follow -up of people whose myelomeningocele lesions were repaired soon after birth shows that higher spinal cord lesions have a worse prognosis than lower lesions, encompassing continence, ability to walk, and capacity to live and work independently.* [PubMed: 22121146]
- Yi Y, Lindemann M, Colligs A, Snowball C. Economic burden of neural tube defects and impact of prevention with folic acid: a literature review. Eur J Pediatr. 2011; 170:1391–1400. [PubMed: 21594574]
- 4. Elwood, JM.; Little, J.; Elwood, JH. Epidemiology and Control of Neural Tube Defects. Oxford Univ. Press; 1992.
- International Center on Birth Defects. International Clearinghouse for Birth Defects Monitoring Systems (ICBDMS), Annual Report 2011 with Data for 2009. International Center on Birth Defects; 2011.
- Li Z, et al. Extremely high prevalence of neural tube defects in a 4 county area in Shanxi Province, China. Birth Defects Res A Clin Mol Teratol. 2006; 76:237–240. [PubMed: 16575897]
- 7. Moore CA, et al. Elevated rates of severe neural tube defects in a high-prevalence area in northern China. Am J Med Genet. 1997; 73:113–118. [PubMed: 9409858]
- Canfield MA, et al. Anencephaly and spina bifida among Hispanics: maternal, sociodemographic, and acculturation factors in the National Birth Defects Prevention Study. Birth Defects Res A Clin Mol Teratol. 2009; 85:637–646. [PubMed: 19334286]
- 9. Cragan JD, et al. Surveillance for anencephaly and spina bifida and the impact of prenatal diagnosis – United States, 1985–1994. MMWR CDC Surveill Summ. 1995; 44:1–13. [PubMed: 7637675]
- Velie EM, Shaw GM. Impact of prenatal diagnosis and elective termination on prevalence and risk estimates of neural tube defects in California, 1989–1991. Am J Epidemiol. 1996; 144:473–479. [PubMed: 8781462]
- Dolk H, Loane M, Garne E. The prevalence of congenital anomalies in Europe. Adv Exp Med Biol. 2010; 686:349–364. [PubMed: 20824455]
- Carter CO, Evans KA. Spina bifida and anencephalus in Greater London. J Med Genet. 1973; 10:209–234. [PubMed: 4590246]
- Rampersaud, E.; Melvin, EC.; Speer, MC. Neural Tube Defects: From Origin to Treatment. Wyszynski, DF., editor. Oxford Univ. Press; 2006. p. 165-175.
- Juriloff DM, Harris MJ. Hypothesis: the female excess in cranial neural tube defects reflects an epigenetic drag of the inactivating X chromosome on the molecular mechanisms of neural fold elevation. Birth Defects Res A Clin Mol Teratol. 2012; 94:849–855. [PubMed: 22753363]
- Leck I. Causation of neural tube defects: clues from epidemiology. Br Med Bull. 1974; 30:158– 163. [PubMed: 4619574]
- Stothard KJ, Tennant PW, Bell R, Rankin J. Maternal overweight and obesity and the risk of congenital anomalies: a systematic review and metaanalysis. JAMA. 2009; 301:636–650. [PubMed: 19211471]
- 17. Waller DK, et al. Prepregnancy obesity as a risk factor for structural birth defects. Arch Pediatr Adolesc Med. 2007; 161:745–750. [PubMed: 17679655]
- Carmichael SL, Rasmussen SA, Shaw GM. Prepregnancy obesity: a complex risk factor for selected birth defects. Birth Defects Res A Clin Mol Teratol. 2010; 88:804–810. This paper provides a critical synoptic view of the importance and complexity of obesity as a risk factor for human birth defects. [PubMed: 20973050]

- Parker SE, Yazdy MM, Tinker SC, Mitchell AA, Werler MM. The impact of folic acid intake on the association among diabetes mellitus, obesity, and spina bifida. Am J Obstet Gynecol. 2013; 209:239–238. [PubMed: 23711668]
- Agopian AJ, Tinker SC, Lupo PJ, Canfield MA, Mitchell LE. Proportion of neural tube defects attributable to known risk factors. Birth Defects Res A Clin Mol Teratol. 2013; 97:42–46. [PubMed: 23427344]
- Stiefel D, Copp AJ, Meuli M. Fetal spina bifida: loss of neural function in utero. J Neurosurg. 2007; 106:213–221. [PubMed: 17465388]
- 22. Harris MJ, Juriloff DM. An update to the list of mouse mutants with neural tube closure defects and advances toward a complete genetic perspective of neural tube closure. Birth Defects Res A Clin Mol Teratol. 2010; 88:653–669. *This article gives an overview of >200 genes in mice that when mutated or knocked out, give rise to a range of NTDs, confirming that various pathways are involved in neuraliton.* [PubMed: 20740593]
- Copp AJ, Greene NDE. Genetics and development of neural tube defects. J Pathol. 2010; 220:217– 230. [PubMed: 19918803]
- Harris MJ, Juriloff DM. Mouse mutants with neural tube closure defects and their role in understanding human neural tube defects. Birth Defects Res A Clin Mol Teratol. 2007; 79:187– 210. [PubMed: 17177317]
- Juriloff DM, Harris MJ. A consideration of the evidence that genetic defects in planar cell polarity contribute to the etiology of human neural tube defects. Birth Defects Res A Clin Mol Teratol. 2012; 94:824–840. [PubMed: 23024041]
- Murdoch JN, et al. Interactions between planar cell polarity genes cause diverse neural tube defects. Dis Model Mech. 2014; 7:1153–1163. [PubMed: 25128525]
- Amorim MR, Lima MA, Castilla EE, Orioli IM. Non-Latin European descent could be a requirement for association of NTDs and MTHFR variant 677C > T: a meta-analysis. Am J Med Genet. 2007; A 143A:1726–1732. [PubMed: 17618486]
- Pickell L, et al. Methylenetetrahydrofolate reductase deficiency and low dietary folate increase embryonic delay and placental abnormalities in mice. Birth Defects Res A Clin Mol Teratol. 2009; 85:531–541. [PubMed: 19215022]
- 29. Narisawa A, et al. Mutations in genes encoding the glycine cleavage system predispose to neural tube defects in mice and humans. Hum Mol Genet. 2012; 21:1496–1503. [PubMed: 22171071]
- Pai YJ, et al. Glycine decarboxylase deficiency causes neural tube defects and features of nonketotic hyperglycinemia in mice. Nat Commun. 2015; 6:6388. [PubMed: 25736695]
- Robert E, Guidbaud P. Maternal valproic acid and congenital neural tube defects. Lancet. 1982; 320:937. [PubMed: 6126782]
- 32. Phiel CJ, et al. Histone deacetylase is a direct target of valproic acid, a potent anticonvulsant, mood stabilizer, and teratogen. J Biol Chem. 2001; 276:36734–36741. [PubMed: 11473107]
- Hendricks KA, Simpson JS, Larsen RD. Neural tube defects along the Texas-Mexico border, 1993– 1995. Am J Epidemiol. 1999; 149:1119–1127. [PubMed: 10369506]
- 34. Marasas WFO, et al. Fumonisins disrupt sphingolipid metabolism, folate transport, and neural tube development in embryo culture and in vivo: a potential risk factor for human neural tube defects among populations consuming fumonisincontaminated maize. J Nutr. 2004; 134:711–716. [PubMed: 15051815]
- 35. Phelan SA, Ito M, Loeken MR. Neural tube defects in embryos of diabetic mice: role of the Pax-3 gene and apoptosis. Diabetes. 1997; 46:1189–1197. [PubMed: 9200655]
- 36. Müller F, O'Rahilly R. The development of the human brain, the closure of the caudal neuropore, and the beginning of secondary neurulation at stage 12. Anat Embryol. 1987; 176:413–430. [PubMed: 3688450]
- Ybot-Gonzalez P, et al. Convergent extension, planarcell- polarity signalling and initiation of mouse neural tube closure. Development. 2007; 134:789–799. [PubMed: 17229766]
- Ybot-Gonzalez P, et al. Neural plate morphogenesis during mouse neurulation is regulated by antagonism of BMP signalling. Development. 2007; 134:3203–3211. [PubMed: 17693602]
- Van Straaten HWM, Copp AJ. Curly tail: a 50-year history of the mouse spina bifida model. Anat Embryol. 2001; 203:225–237. [PubMed: 11396850]

- Schoenwolf GC. Histological and ultrastructural studies of secondary neurulation of mouse embryos. Am J Anat. 1984; 169:361–374. [PubMed: 6731331]
- 41. Wilson V, Olivera-Martinez I, Storey KG. Stem cells, signals and vertebrate body axis extension. Development. 2009; 136:1591–1604. *This paper reviews the important studies that have shown the existence of multipotent progenitor cells at the caudal extremity of the embryo, and that have determined the signalling pathways involved in secondary neurulation and formation of the lower body axis.* [PubMed: 19395637]
- Finn MA, Walker ML. Spinal lipomas: clinical spectrum, embryology, and treatment. Neurosurg Focus. 2007; 23:E10. [PubMed: 17961016]
- 43. Barkovich, AJ.; Raybaud, C. Pediatric Neuroimaging. Lippincott Williams & Wilkins; 2011.
- 44. McLone DG, Knepper PA. The cause of Chiari II malformation: a unified theory. Pediatr Neurosci. 1989; 15:1–12. [PubMed: 2699756]
- Juranek J, Dennis M, Cirino PT, El-Messidi L, Fletcher JM. The cerebellum in children with spina bifida and Chiari II malformation: quantitative volumetrics by region. Cerebellum. 2010; 9:240– 248. [PubMed: 20143197]
- Fletcher JM, et al. Spinal lesion level in spina bifida: a source of neural and cognitive heterogeneity. J Neurosurg. 2005; 102:268–279. [PubMed: 15881750]
- Ware AL, et al. Anatomical and diffusion MRI of deep gray matter in pediatric spina bifida. Neuroimage Clin. 2014; 5:120–127. [PubMed: 25057465]
- Treble-Barna A, et al. Prospective and episodic memory in relation to hippocampal volume in adults with spina bifida myelomeningocele. Neuropsychology. 2014; 29:92–101. [PubMed: 25068670]
- Barkovich AJ, Norman D. Anomalies of the corpus callosum: correlation with further anomalies of the brain. Am J Roentgenol. 1988; 151:171–179. [PubMed: 3259802]
- 50. Crawley JT, et al. Structure, integrity, and function of the hypoplastic corpus callosum in spina bifida myelomeningocele. Brain Connect. 2014; 4:608–618. [PubMed: 25014561]
- 51. Herweh C, et al. DTI of commissural fibers in patients with Chiari II-malformation. Neuroimage. 2009; 44:306–311. [PubMed: 18849000]
- 52. Erol FS, Ozturk S, Akgun B, Cakin H, Kaplan M. How innocent is corpus callosum dysgenesis? Pediatr Neurosurg. 2013; 49:24–28. [PubMed: 24192232]
- 53. Juranek J, et al. Neocortical reorganization in spina bifida. Neuroimage. 2008; 40:1516–1522. [PubMed: 18337124]
- 54. Del Bigio MR. Neuropathology and structural changes in hydrocephalus. Dev Disabil Res Rev. 2010; 16:16–22. This report integrates the results of animal and human studies to further our understanding of the effects of hydrocephalus on the brain. [PubMed: 20419767]
- 55. Hasan KM, et al. White matter microstructural abnormalities in children with spina bifida myelomeningocele and hydrocephalus: a diffusion tensor tractography study of the association pathways. J Magn Reson Imaging. 2008; 27:700–709. [PubMed: 18302204]
- 56. Ou X, Glasier CM, Snow JH. Diffusion tensor imaging evaluation of white matter in adolescents with myelomeningocele and Chiari II malformation. Pediatr Radiol. 2011; 41:1407–1415. [PubMed: 21725712]
- Williams VJ, et al. Examination of frontal and parietal tectocortical attention pathways in spina bifida meningomyelocele using probabilistic diffusion tractography. Brain Connect. 2013; 3:512– 522. [PubMed: 23937233]
- Hampton LE, et al. Hydrocephalus status in spina bifida: an evaluation of variations in neuropsychological outcomes. J Neurosurg Pediatr. 2011; 8:289–298. [PubMed: 21882921]
- Treble A, Juranek J, Stuebing KK, Dennis M, Fletcher JM. Functional significance of atypical cortical organization in spina bifida myelomeningocele: relations of cortical thickness and gyrification with IQ and fine motor dexterity. Cereb Cortex. 2013; 23:2357–2369. [PubMed: 22875857]
- Dennis M, Salman MS, Juranek J, Fletcher JM. Cerebellar motor function in spina bifida meningomyelocele. Cerebellum. 2010; 9:484–498. [PubMed: 20652468]

- Treble-Barna A, Kulesz PA, Dennis M, Fletcher JM. Covert orienting in three etiologies of congenital hydrocephalus: the effect of midbrain and posterior fossa dysmorphology. J Int Neuropsychol Soc. 2014; 20:268–277. [PubMed: 24528548]
- Hannay HJ, et al. Auditory interhemispheric transfer in relation to patterns of partial agenesis and hypoplasia of the corpus callosum in spina bifida meningomyelocele. J Int Neuropsychol Soc. 2008; 14:771–781. [PubMed: 18764972]
- 63. Taylor HB, et al. Motor contingency learning and infants with spina bifida. J Int Neuropsychol Soc. 2013; 19:206–215. [PubMed: 23298791]
- 64. Dennis M, Landry SH, Barnes M, Fletcher JM. A model of neurocognitive function in spina bifida over the life span. J Int Neuropsychol Soc. 2006; 12:285–296. *This work provides a framework for understanding the variability in cognitive and motor outcomes for people with myelomeningocele, based on genetic, neurological and environmental factors.* [PubMed: 16573862]
- 65. Brock DJH, Sutcliffe RG. Early prenatal diagnosis of anencephaly. Lancet. 1972; 300:1252–1253. [PubMed: 4117742]
- 66. Seller MJ, Campbell S, Coltart TM, Singer JD. Early termination of anencephalic pregnancy after detection by raised alpha-fetoprotein levels. Lancet. 1973; 302:73. [PubMed: 4123622]
- 67. Amniotic fluid acetylcholinesterase electrophoresis as a secondary test in the diagnosis of anencephaly and open spina bifida in early pregnancy Report of the Collaborative Acetylcholinesterase Study. Lancet. 1981; 318:321–324. [No authors listed.].
- Wald NJ, et al. Maternal serum-alpha-fetoprotein measurement in antenatal screening for anencephaly and spina bifida in early pregnancy. Report of UK collaborative study on alphafetoprotein in relation to neural-tube defects. Lancet. 1977; 309:1323. [PubMed: 69055]
- 69. Wald NJ. Prenatal screening for open neural tube defects and Down syndrome: three decades of progress. Prenat Diag. 2010; 30:619–621.
- Campbell S, Pryse-Davies J, Coltart TM, Seller MJ, Singer JD. Ultrasound in the diagnosis of spina bifida. Lancet. 1975; 305:1065–1068. [PubMed: 48732]
- 71. Wald N, Cuckle H, Boreham J, Stirrat G. Small biparietal diameter of fetuses with spina bifida: implications for antenatal screening. Br J Obstet Gynaecol. 1980; 87:219–221. [PubMed: 7387924]
- Biggio, JR Jr; Owen, J.; Wenstrom, KD.; Oakes, WJ. Can prenatal ultrasound findings predict ambulatory status in fetuses with open spina bifida? Am J Obstet Gynecol. 2001; 185:1016–1020. [PubMed: 11717624]
- 73. Nicolaides KH, Gabbe SG, Campbell S, Guidetti R. Ultrasound screening for spina bifida: cranial and cerebellar signs. Lancet. 1986; 328:72–74. [PubMed: 2425202]
- Nyberg DA, Mack LA, Hirsch J, Mahony BS. Abnormalities of fetal cranial contour in sonographic detection of spina bifida: evaluation of the "lemon" sign. Radiology. 1988; 167:387– 392. [PubMed: 3282259]
- Penso C, Redline RW, Benacerraf BR. A sonographic sign which predicts which fetuses with hydrocephalus have an associated neural tube defect. J Ultrasound Med. 1987; 6:307–311. [PubMed: 3302296]
- 76. Thiagarajah S, et al. Early diagnosis of spina bifida: the value of cranial ultrasound markers. Obstet Gynecol. 1990; 76:54–57. [PubMed: 2193270]
- 77. Bahlmann F, et al. Cranial and cerebral signs in the diagnosis of spina bifida between 18 and 22 weeks of gestation: a German multicenter study. Prenat Diag. 2014; 35:228–235.
- Blumenfeld Z, Siegler E, Bronshtein M. The early diagnosis of neural tube defects. Prenat Diag. 1993; 13:863–871.
- Van den Hof MC, Nicolaides KH, Campbell J, Campbell S. Evaluation of the lemon and banana signs in one hundred thirty fetuses with open spina bifida. Am J Obstet Gynecol. 1990; 162:322– 327. This investigation demonstrates the importance of the cranial signs in prenatal ultrasonography screening for spina bifida. [PubMed: 2178424]
- 80. Chitty LS. Ultrasound screening for fetal abnormalities. Prenat Diag. 1995; 15:1241–1257.
- Rankin J, Glinianaia S, Brown R, Renwick M. The changing prevalence of neural tube defects: a population-based study in the north of England, 1984–1996. Paediatr Perinat Epidemiol. 2000; 14:104–110. [PubMed: 10791652]

- 82. NHS Fetal Anomaly Screening Programme Standards. 2015. http:// www.fetalanomaly.screening.nhs.uk/standards[No authors listed.]UK National Screening Committee [online]
- Kennedy D, Chitayat D, Winsor EJT, Silver M, Toi A. Prenatally diagnosed neural tube defects: ultrasound, chromosome, and autopsy or postnatal findings in 212 cases. Am J Med Genet. 1998; 77:317–321. This work studies the underlying aetiology of NTDs and demonstrates the benefit of autopsy and other investigations in determining aetiology. [PubMed: 9600743]
- 84. Buyukkurt S, et al. Prenatal determination of the upper lesion level of spina bifida with threedimensional ultrasound. Fetal Diagn Ther. 2013; 33:36–40. [PubMed: 22986465]
- Van Der Vossen S, et al. Role of prenatal ultrasound in predicting survival and mental and motor functioning in children with spina bifida. Ultrasound Obstet Gynecol. 2009; 34:253–258. [PubMed: 19670337]
- 86. Obican SG, Finnell RH, Mills JL, Shaw GM, Scialli AR. Folic acid in early pregnancy: a public health success story. FASEB J. 2010; 24:4167–4174. *This paper nicely summarizes the very extensive literature on folic acid and NTDs, including data obtained from human genetic studies and from animal experiments.* [PubMed: 20631328]
- Smithells RW, Sheppard S, Schorah CJ. Vitamin deficiencies and neural tube defects. Arch Dis Child. 1976; 51:944–950. [PubMed: 1015847]
- 88. Smithells RW, et al. Apparent prevention of neural tube defects by periconceptional vitamin supplementation. Arch Dis Child. 1981; 56:911–918. [PubMed: 7332338]
- 89. MRC Vitamin Study Research Group. Prevention of neural tube defects: results of the Medical Research Council Vitamin Study. Lancet. 1991; 338:131–137. *This is the randomized clinical trial* on which primary prevention of spina bifida by folic acid is based. [PubMed: 1677062]
- 90. Czeizel AE, Dudás I. Prevention of the first occurrence of neural-tube defects by periconceptional vitamin supplementation. N Engl J Med. 1992; 327:1832–1835. [PubMed: 1307234]
- 91. Canfield MA, et al. Changes in the birth prevalence of selected birth defects after grain fortification with folic acid in the United States: findings from a multistate population-based study. Birth Defects Res A Clin Mol Teratol. 2005; 73:679–689. [PubMed: 16240378]
- 92. Cortes F, Mellado C, Pardo RA, Villarroel LA, Hertrampf E. Wheat flour fortification with folic acid: changes in neural tube defects rates in Chile. Am J Med Genet. 2012; A 158A:1885–1890. [PubMed: 22711368]
- Chen LT, Rivera MA. The Costa Rican experience: reduction of neural tube defects following food fortification programs. Nutr Rev. 2004; 62:S40–S43. [PubMed: 15298447]
- 94. De Wals P, et al. Reduction in neural-tube defects after folic acid fortification in Canada. N Engl J Med. 2007; 357:135–142. [PubMed: 17625125]
- 95. Sayed AR, Bourne D, Pattinson R, Nixon J, Henderson B. Decline in the prevalence of neural tube defects following folic acid fortification and its cost-benefit in South Africa. Birth Defects Res A Clin Mol Teratol. 2008; 82:211–216. [PubMed: 18338391]
- 96. Safdar OY, Al-Dabbagh AA, Abuelieneen WA, Kari JA. Decline in the incidence of neural tube defects after the national fortification of flour (1997–2005). Saudi Med J. 2007; 28:1227–1229. [PubMed: 17676207]
- 97. Pacheco SS, Braga C, Souza AI, Figueiroa JN. Effects of folic acid fortification on the prevalence of neural tube defects. Rev Saude Publica. 2009; 43:565–571. [PubMed: 19488664]
- 98. Ricks DJ, et al. Peru's national folic acid fortification program and its effect on neural tube defects in Lima. Rev Panam Salud Pubica. 2012; 32:391–398.
- Bower C, D'Antoine H, Stanley FJ. Neural tube defects in Australia: trends in encephaloceles and other neural tube defects before and after promotion of folic acid supplementation and voluntary food fortification. Birth Defects Res A Clin Mol Teratol. 2009; 85:269–273. [PubMed: 19180646]
- 100. Oakley, GP Jr. Folic acid-preventable spina bifida: a good start but much to be done. Am J Prev Med. 2010; 38:569–570. [PubMed: 20409505]
- 101. Heseker HB, Mason JB, Selhub J, Rosenberg IH, Jacques PF. Not all cases of neural-tube defect can be prevented by increasing the intake of folic acid. Br J Nutr. 2009; 102:173–180. [PubMed: 19079944]

- 102. Osterhues A, Ali NS, Michels KB. The role of folic acid fortification in neural tube defects: a review. Crit Rev Food Sci Nutr. 2013; 53:1180–1190. [PubMed: 24007422]
- 103. Rintoul NE, et al. A new look at myelomeningoceles: functional level, vertebral level, shunting, and the implications for fetal intervention. Pediatrics. 2002; 109:409–413. [PubMed: 11875133]
- 104. Kulkarni AV, et al. Endoscopic third ventriculostomy and choroid plexus cauterization in infants with hydrocephalus: a retrospective Hydrocephalus Clinical Research Network study. J Neurosurg Pediatr. 2014; 14:224–229. [PubMed: 24995823]
- 105. McComb JG. Spinal and cranial neural tube defects. Semin Pediatr Neurol. 1997; 4:156–166. [PubMed: 9323786]
- Bauer SB. The management of the myelodysplastic child: a paradigm shift. BJU Int. 2003; 92:23– 28. (Suppl. 1). [PubMed: 12969005]
- 107. Leibold S, Ekmark E, Adams RC. Decisionmaking for a successful bowel continence program. Eur J Pediatr Surg. 2000; 10(Suppl. 1):26–30. [PubMed: 11214828]
- 108. Perez M, Lemelle JL, Barthelme H, Marquand D, Schmitt M. Bowel management with antegrade colonic enema using a Malone or a Monti conduit – clinical results. Eur J Pediatr Surg. 2001; 11:315–318. [PubMed: 11719869]
- 109. Adzick NS. Fetal surgery for myelomeningocele: trials and tribulations. Isabella Forshall Lecture. J Pediatr Surg. 2012; 47:273–281. [PubMed: 22325376]
- 110. Sutton LN, et al. Improvement in hindbrain herniation demonstrated by serial fetal magnetic resonance imaging following fetal surgery for myelomeningocele. JAMA. 1999; 282:1826–1831. [PubMed: 10573273]
- 111. Bruner JP, et al. Fetal surgery for myelomeningocele and the incidence of shunt- dependent hydrocephalus. JAMA. 1999; 282:1819–1825. [PubMed: 10573272]
- 112. Bouchard S, et al. Correction of hindbrain herniation and anatomy of the vermis after in utero repair of myelomeningocele in sheep. J Pediatr Surg. 2003; 38:451–458. [PubMed: 12632366]
- Quinn TM, Hubbard AM, Adzick NS. Prenatal magnetic resonance imaging enhances fetal diagnosis. J Pediatr Surg. 1998; 33:553–558. [PubMed: 9574750]
- 114. Adzick NS, et al. A randomized trial of prenatal versus postnatal repair of myelomeningocele. N Engl J Med. 2011; 364:993–1004. This prospective randomized clinical trial shows that prenatal repair reduces the need for a ventriculoperitoneal shunt and improves motor outcomes when compared with postnatal repair. Fetal and maternal risks relating to fetal surgery are quantified. [PubMed: 21306277]
- 115. Rychik J, et al. Acute cardiovascular effects of fetal surgery in the human. Circulation. 2004; 110:1549–1556. [PubMed: 15353490]
- 116. Adzick NS, Sutton LN, Crombleholme TM, Flake AW. Successful fetal surgery for spina bifida. Lancet. 1998; 352:1675–1676. This is the first report of successful fetal surgery for spina bifida in an early-gestation human fetus. [PubMed: 9853442]
- 117. Tulipan N, Hernanz-Schulman M, Bruner JP. Reduced hindbrain herniation after intrauterine myelomeningocele repair: a report of four cases. Pediatr Neurosurg. 1998; 29:274–278. [PubMed: 9917546]
- 118. Black, MM.; Matula, K. Essentials of Bayley Scales of Infant Development. Wiley; 1999.
- 119. Werner EF, et al. Evaluating the cost-effectiveness of prenatal surgery for myelomeningocele: a decision analysis. Ultrasound Obstet Gynecol. 2012; 40:158–164. [PubMed: 22511529]
- 120. Moldenhauer JS, et al. Fetal myelomeningocele repair: the post-MOMS experience at the Children's Hospital of Philadelphia. Fetal Diagn Ther. 2014; 37:235–240. [PubMed: 25138132]
- 121. Cohen AR, et al. Position statement on fetal myelomeningocele repair. Am J Obstet Gynecol. 2014; 210:107–111. [PubMed: 24055581]
- 122. Greenley, RN.; Holmbeck, GN.; Zukerman, J.; Buck, CF. Neural Tube Defects: From Origin to Treatment. Wyszynski, DF., editor. Oxford Univ. Press; 2006. p. 307-324.
- 123. Kelly LM, Zebracki K, Holmbeck GN, Gershenson L. Adolescent development and family functioning in youth with spina bifida. J Pediatr Rehabil Med. 2008; 1:291–302. [PubMed: 21791782]
- 124. Singh DK. Families of children with spina bifida: a review. J Dev Phys Disabil. 2003; 15:37-55.

- 125. Murray, CB., et al. A longitudinal examination of health-related quality of life in children and adolescents with spina bifida. J Pediatr Psychol. 2014. http://dx.doi.org/10.1093/jpepsy/jsu098
- 126. Sawin KJ, Bellin MH. Quality of life in individuals with spina bifida: a research update. Dev Disabil Res Rev. 2010; 16:47–59. *This report provides an up-to-date review of the research literature on quality of life in individuals with spina bifida*. [PubMed: 20419771]
- 127. Freeman KA, Smith K, Adams E, Mizokawa S, Neville-Jan A. Is continence status associated with quality of life in young children with spina bifida? J Pediatr Rehabil Med. 2013; 6:215–223. [PubMed: 24705656]
- 128. Cope H, et al. Outcome and life satisfaction of adults with myelomeningocele. Disabil Health J. 2013; 6:236–243. [PubMed: 23769483]
- 129. Dicianno BE, Gaines A, Collins DM, Lee S. Mobility, assistive technology use, and social integration among adults with spina bifida. Am J Phys Med Rehabil. 2009; 88:533–541. [PubMed: 19542778]
- 130. Bellin MH, et al. Family satisfaction, pain, and quality-of-life in emerging adults with spina bifida: a longitudinal analysis. Am J Phys Med Rehabil. 2013; 92:641–655. [PubMed: 23867887]
- 131. Holmbeck GN, et al. A multimethod, multiinformant, and multidimensional perspective on psychosocial adjustment in preadolescents with spina bifida. J Consult Clin Psychol. 2003; 71:782–796. [PubMed: 12924683]
- 132. Holmbeck GN, et al. Trajectories of psychosocial adjustment in adolescents with spina bifida: a 6year, four-wave longitudinal follow-up. J Consult Clin Psychol. 2010; 78:511–525. *This longitudinal study of young people with spina bifida reveals areas of psychological adjustment difficulties as well as areas of psychosocial resilience*. [PubMed: 20658808]
- 133. Shields N, Taylor NF, Dodd KJ. Self-concept in children with spina bifida compared with typically developing children. Dev Med Child Neurol. 2008; 50:733–743. [PubMed: 18834386]
- 134. Blum RW, Resnick MD, Nelson R, St Germaine A. Family and peer issues among adolescents with spina bifida and cerebral palsy. Pediatrics. 1991; 88:280–285. [PubMed: 1861926]
- 135. Ellerton ML, Stewart MJ, Ritchie JA, Hirth AM. Social support in children with a chronic condition. Can J Nurs Res. 1996; 28:15–36. [PubMed: 9128474]
- 136. Davis BE, Shurtleff DB, Walker WO, Seidel KD, Duguay S. Acquisition of autonomy skills in adolescents with myelomeningocele. Dev Med Child Neurol. 2006; 48:253–258. [PubMed: 16542511]
- 137. Friedman D, Holmbeck GN, DeLucia C, Jandasek B, Zebracki K. Trajectories of autonomy development across the adolescent transition in children with spina bifida. Rehabil Psychol. 2009; 54:16–27. [PubMed: 19618699]
- 138. Holmbeck GN, et al. Observed and perceived parental overprotection in relation to psychosocial adjustment in preadolescents with a physical disability: the mediational role of behavioral autonomy. J Consult Clin Psychol. 2002; 70:96–110. [PubMed: 11860060]
- 139. Holmbeck GN, Greenley RN, Coakley RM, Greco J, Hagstrom J. Family functioning in children and adolescents with spina bifida: an evidence-based review of research and interventions. J Dev Behav Pediatr. 2006; 27:249–277. This literature review focuses on basic psychosocial research and interventions that reveal the lack of interventions for individuals with spina bifida and their families, as compared with the number of interventions that are available for individuals with other chronic health conditions. [PubMed: 16775524]
- 140. Costigan CL, Floyd FJ, Harter KSM, McClintock JC. Family process and adaptation to children with mental retardation: Disruption and resilience in family problems-solving interactions. J Fam Psychol. 1997; 11:515–529.
- Ammerman R, et al. Psychiatric symptomatology and family functioning in children and adolescents with spina bifida. J Clin Psychol Med Settings. 1998; 5:449–465.
- 142. Wiegner S, Donders J. Predictors of parental distress after congenital disabilities. J Dev Behav Pediatr. 2000; 21:271–277. [PubMed: 10972250]
- 143. Holmbeck GN, Coakley RM, Hommeyer JS, Shapera WE, Westhoven VC. Observed and perceived dyadic and systemic functioning in families of preadolescents with spina bifida. J Pediatr Psychol. 2002; 27:177–189. [PubMed: 11821501]

- 144. Cappelli M, McGarth PJ, Daniels T, Manion I, Schillinger J. Marital quality of parents of children with spina bifida: a case-comparison study. J Dev Behav Pediatr. 1994; 15:320–326. [PubMed: 7868699]
- 145. Holmbeck GN, et al. Maternal, paternal, and marital functioning in families of preadolescents with spina bifida. J Pediatr Psychol. 1997; 22:167–181. [PubMed: 9114641]
- 146. Spaulding BR, Morgan SB. Spina bifida children and their parents: a population prone to family dysfunction? J Pediatr Psychol. 1986; 11:359–374. [PubMed: 3534207]
- 147. Vermaes IP, Janssens JM, Bosman AM, Gerris JR. Parents' psychological adjustment in families of children with spina bifida: a meta-analysis. BMC Pediatr. 2005; 5:32–44. [PubMed: 16120229]
- 148. Vermaes IP, Gerris JR, Janssens JM. Parents' social adjustment in families of children with spina bifida: a theory-driven review. J Pediatr Psychol. 2007; 32:1214–1226. [PubMed: 17634186]
- 149. Grosse S, Flores A, Ouyang L, Robbins J, Tilford J. Impact of spina bifida on parental caregivers: findings from a survey of Arkansas families. J Child Fam Stud. 2009; 18:574–581.
- 150. Sawin KJ, et al. The experience of parenting an adolescent with spina bifida. Rehabil Nurs. 2003; 28:173–185. [PubMed: 14649165]
- 151. Macias M, Clifford S, Saylor C, Kreh S. Predictors of parenting stress in families of children with spina bifida. Child Health Care. 2001; 30:57–65.
- 152. Bellin MH, Bentley KJ, Sawin KJ. Factors associated with the psychological and behavioral adjustment of siblings of youths with spina bifida. Fam Syst Health. 2009; 27:1–15. [PubMed: 19630441]
- 153. Bowman RM, McLone DG, Grant JA, Tomita T, Ito JA. Spina bifida outcome: a 25 year prospective. Pediatr Neurosurg. 2001; 34:114–120. [PubMed: 11359098]
- 154. Oakeshott P, Hunt GM, Poulton A, Reid F. Expectation of life and unexpected death in open spina bifida: a 40-year complete, non-selective, longitudinal cohort study. Dev Med Child Neurol. 2010; 52:749–753. [PubMed: 20015251]
- 155. Holmbeck, GN.; Bauman, L.; Essner, B.; Kelly, L.; Zebracki, K. Launching into Adulthood: An Integrated Response to Support Transition of Youth with Chronic Health Conditions and Disabilities. Lollar, D., editor. Brookes; 2010. p. 21-47.
- 156. Liptak GS, Kennedy JA, Dosa NP. Youth with spina bifida and transitions: health and social participation in a nationally represented sample. J Pediatr. 2010; 157:584–588. [PubMed: 20488456]
- 157. Sawyer SM, et al. Young people with spina bifida: transfer from paediatric to adult health care. J Paediatr Child Health. 1998; 34:414–417. [PubMed: 9767501]
- 158. Bellin MH, et al. Correlates of depressive and anxiety symptoms in young adults with spina bifida. J Pediatr Psychol. 2010; 35:778–789. [PubMed: 19880443]
- 159. Murray CB, et al. The influence of social adjustment on normative and risky health behaviors in emerging PRIMER 16 | 2015 | VOLUME 1 www.nature.com/nrdp © 2015 Macmillan Publishers Limited All rights reserved adults with spina bifida. Health Psychol. 2014; 33:1153–1163. [PubMed: 24490647]
- Cohen P, Kasen S, Chen H, Hartmark C, Gordon K. Variations in patterns of developmental transitions in the emerging adulthood period. Dev Psychol. 2003; 39:657–669. [PubMed: 12859120]
- 161. Zukerman JM, Devine KA, Holmbeck GN. Adolescent predictors of emerging adulthood milestones in youth with spina bifida. J Pediatr Psychol. 2011; 36:265–276. [PubMed: 20855288]
- 162. McDonnell GV, McCann JP. Link between the CSF shunt and achievement in adults with spina bifida. J Neurol Neurosurg Psychiatry. 2000; 68:800. [PubMed: 10877634]
- 163. Roach JW, Short BF, Saltzman HM. Adult consequences of spina bifida: a cohort study. Clin Orthop Relat Res. 2011; 469:1246–1252. [PubMed: 20878278]
- 164. Hamilton, S.; Hamilton, M. Emerging Adults in America: Coming of Age in the 21st Century. Arnett, J.; Tanner, J., editors. American Psychological Association; 2006. p. 257-277.
- 165. Gerhardt CA, et al. Educational and occupational outcomes among survivors of childhood cancer during the transition to emerging adulthood. J Dev Behav Pediatr. 2007; 28:448–455. [PubMed: 18091089]

- 166. Verhoef M, et al. Sex education, relationships, and sexuality in young adults with spina bifida. Arch Phys Med Rehabil. 2005; 86:979–987. [PubMed: 15895345]
- 167. Sawin KJ, Buran CF, Brei TJ, Fastenau PS. Sexuality issues in adolescents with a chronic neurological condition. J Perinat Educ. 2002; 11:22–34. [PubMed: 17273283]
- 168. Sawyer SM, Roberts KV. Sexual and reproductive health in young people with spina bifida. Dev Med Child Neurol. 1999; 41:671–675. [PubMed: 10587043]
- 169. Shurtleff DB, Walker WO, Duguay S, Peterson D, Cardenas D. Obesity and myelomeningocele: anthropometric measures. J Spinal Cord Med. 2010; 33:410–419. [PubMed: 21061901]
- 170. Dosa NP, Foley JT, Eckrich M, Woodall-Ruff D, Liptak GS. Obesity across the lifespan among persons with spina bifida. Disabil Rehabil. 2009; 31:914–920. [PubMed: 19037774]
- 171. Boudos RM, Mukherjee S. Barriers to community participation: teens and young adults with spina bifida. J Pediatr Rehabil Med. 2008; 1:303–310. [PubMed: 21791783]
- 172. Kelly EH, Altiok H, Gorzkowski JA, Abrams JR, Vogel LC. How does participation of youth with spina bifida vary by age? Clin Orthop Relat Res. 2011; 469:1236–1245. [PubMed: 21116755]
- 173. Barf HA, et al. Restrictions in social participation of young adults with spina bifida. Disabil Rehabil. 2009; 31:921–927. [PubMed: 19116807]
- 174. Park M, Mulye T, Adams S, Brindis C, Irwin CE Jr. The health status of young adults in the United States. J Adolesc Health. 2006; 39:305–317. [PubMed: 16919791]
- 175. Dicianno BE, et al. Rehabilitation and medical management of the adult with spina bifida. Am J Phys Med Rehabil. 2008; 87:1027–1050. [PubMed: 18923330]
- 176. Schriner KF, Roessler RT, Johnson P. Identifying the employment concerns of people with spina bifida. J Appl Rehabil Counsel. 1993; 24:32.
- 177. Krupp DR, et al. Missing genetic risk in neural tube defects: can exome sequencing yield an insight? Birth Defects Res A Clin Mol Teratol. 2014; 100:642–646. [PubMed: 25044326]
- 178. Greene ND, Stanier P, Moore GE. The emerging role of epigenetic mechanisms in the aetiology of neural tube defects. Epigenetics. 2011; 6:875–883. [PubMed: 21613818]
- 179. Wilde JJ, Petersen JR, Niswander L. Genetic, epigenetic, and environmental contributions to neural tube closure. Annu Rev Genet. 2014; 48:583–611. [PubMed: 25292356]
- 180. Chen R, et al. Personal omics profiling reveals dynamic molecular and medical phenotypes. Cell. 2012; 148:1293–1307. This paper provides the first description of a method for providing a personal health profile based on a variety of computational and omics techniques, including genomic, gene expression, protein, metabolic and autoantibody data. [PubMed: 22424236]
- 181. Copp AJ, Greene NDE, Murdoch JN. The genetic basis of mammalian neurulation. Nat Rev Genet. 2003; 4:784–793. [PubMed: 13679871]
- 182. Hook EB, Czeizel AE. Can terathanasia explain the protective effect of folic-acid supplementation on birth defects? Lancet. 1997; 350:513–515. [PubMed: 9274597]
- 183. Marean A, Graf A, Zhang Y, Niswander L. Folic acid supplementation can adversely affect murine neural tube closure and embryonic survival. Hum Mol Genet. 2011; 20:3678–3683. [PubMed: 21693562]
- 184. Burren KA, et al. Gene–environment interactions in the causation of neural tube defects: folate deficiency increases susceptibility conferred by loss of Pax3 function. Hum Mol Genet. 2008; 17:3675–3685. This study in a well-defined mouse model of NTDs confirms that severe folate deficiency during pregnancy is not sufficient to cause neural tube defects, but that it is a risk factor in the presence of a genetic predisposition. [PubMed: 18753144]
- 185. Molloy AM, et al. Maternal vitamin B12 status and risk of neural tube defects in a population with high neural tube defect prevalence and no folic acid fortification. Pediatrics. 2009; 123:917– 923. [PubMed: 19255021]
- 186. Czeizel AE, Dudas I, Paput L, Banhidy F. Prevention of neural-tube defects with periconceptional folic acid, methylfolate, or multivitamins? Ann Nutr Metab. 2011; 58:263–271. [PubMed: 21865678]
- 187. Leung KY, de Castro SC, Savery D, Copp AJ, Greene ND. Nucleotide precursors prevent folic acid resistant neural tube defects in the mouse. Brain. 2013; 136:2836–2841. [PubMed: 23935126]

- Greene NDE, Copp AJ. Inositol prevents folate resistant neural tube defects in the mouse. Nat Med. 1997; 3:60–66. [PubMed: 8986742]
- 189. Cavalli P, Tonni G, Grosso E, Poggiani C. Effects of inositol supplementation in a cohort of mothers at risk of producing an NTD pregnancy. Birth Defects Res A Clin Mol Teratol. 2011; 91:962–965. This is the first study showing that inositol supplementation is safe in mothers at high risk of pregnancy complicated by NTDs. [PubMed: 21956977]
- 190. Copp, AJ.; Greene, ND.; Chitty, LS. Prevention of Neural Tube Defects by Inositol in Conjunction With Folic Acid (PONTI Study). 2015. https://clinicaltrials.gov/ct2/show/ NCT00452829[online]
- 191. Fauza DO, Jennings RW, Teng YD, Snyder EY. Neural stem cell delivery to the spinal cord in an ovine model of fetal surgery for spina bifida. Surgery. 2008; 144:367–373. [PubMed: 18707035]
- 192. Li H, et al. Therapeutic potential of in utero mesenchymal stem cell (MSCs) transplantation in rat foetuses with spina bifida aperta. J Cell Mol Med. 2012; 16:1606–1617. [PubMed: 22004004]
- 193. Saadai P, et al. Human induced pluripotent stem cellderived neural crest stem cells integrate into the injured spinal cord in the fetal lamb model of myelomeningocele. J Pediatr Surg. 2013; 48:158–163. [PubMed: 23331809]
- 194. Hosper NA, Bank RA, van den Berg PP. Human amniotic fluid-derived mesenchymal cells from fetuses with a neural tube defect do not deposit collagen type I protein after TGF-B1 stimulation in vitro. Stem Cells Dev. 2013; 23:555–562. [PubMed: 24171700]
- 195. Stubberud J, Langenbahn D, Levine B, Stanghelle J, Schanke AK. Emotional health and coping in spina bifida after goal management training: a randomized controlled trial. Rehabil Psychol. 2014; 60:1–16. [PubMed: 25496433]
- 196. O'Mahar K, Holmbeck GN, Jandasek B, Zukerman J. A camp-based intervention targeting independence among individuals with spina bifida. J Pediatr Psychol. 2010; 35:848–856. [PubMed: 20026569]
- 197. Holbein CE, et al. A camp-based psychosocial intervention to promote independence and social function in individuals with spina bifida: moderators of treatment effectiveness. J Pediatr Psychol. 2013; 38:412–424. [PubMed: 23435204]
- 198. Grewal J, Carmichael SL, Ma C, Lammer EJ, Shaw GM. Maternal periconceptional smoking and alcohol consumption and risk for select congenital anomalies. Birth Defects Res A Clin Mol Teratol. 2008; 82:519–526. [PubMed: 18481814]
- 199. Schmidt RJ, et al. Maternal caffeine consumption and risk of neural tube defects. Birth Defects Res A Clin Mol Teratol. 2009; 85:879–889. [PubMed: 19711421]
- 200. Kirke PN, et al. Maternal plasma folate and vitamin B12 are independent risk factors for neural tube defects. Q J Med. 1993; 86:703–708. [PubMed: 8265769]
- 201. Carmichael SL, et al. Reduced risks of neural tube defects and orofacial clefts with higher diet quality. Arch Pediatr Adolesc Med. 2012; 166:121–126. [PubMed: 21969361]
- 202. Yazdy MM, Mitchell AA, Liu S, Werler MM. Maternal dietary glycaemic intake during pregnancy and the risk of birth defects. Paediatr Perinat Epidemiol. 2011; 25:340–346. [PubMed: 21649676]
- 203. Shaw GM, Velie EM, Schaffer DM. Is dietary intake of methionine associated with a reduction in risk for neural tube defect-affected pregnancies. Teratology. 1997; 56:295–299. [PubMed: 9451752]
- 204. Shaw GM, et al. Choline and risk of neural tube defects in a folate-fortified population. Epidemiology. 2009; 20:714–719. [PubMed: 19593156]
- 205. Ray JG, Blom HJ. Vitamin B12 insufficiency and the risk of fetal neural tube defects. Q J Med. 2003; 96:289–295.
- 206. Schorah CJ, Wild J, Hartley R, Sheppard S, Smithells RW. The effect of periconceptional supplementation on blood vitamin concentrations in women at recurrence risk for neural tube defect. Br J Nutr. 1983; 49:203–211. [PubMed: 6830748]
- 207. Velie EM, et al. Maternal supplemental and dietary zinc intake and the occurrence of neural tube defects in California. Am J Epidemiol. 1999; 150:605–616. [PubMed: 10490000]

- 208. Moretti ME, Bar-Oz B, Fried S, Koren G. Maternal hyperthermia and the risk for neural tube defects in offspring: systematic review and metaanalysis. Epidemiology. 2005; 16:216–219. [PubMed: 15703536]
- 209. Wasserman CR, Shaw GM, Selvin S, Gould JB, Syme SL. Socioeconomic status, neighborhood social conditions, and neural tube defects. Am J Publ Health. 1998; 88:1674–1680.
- 210. Shaw GM, Todoroff K, Velie EM, Lammer EJ. Maternal illness, including fever, and medication use as risk factors for neural tube defects. Teratology. 1998; 57:1–7. [PubMed: 9516745]
- 211. Becerra JE, Khoury MJ, Cordero JF, Erickson JD. Diabetes mellitus during pregnancy and the risks for specific birth defects: a population-based case-control study. Pediatrics. 1990; 85:1–9. [PubMed: 2404255]
- 212. Carmichael SL, Shaw GM. Maternal life event stress and congenital anomalies. Epidemiology. 2000; 11:30–35. [PubMed: 10615840]
- Suarez L, Cardarelli K, Hendricks K. Maternal stress, social support, and risk of neural tube defects among Mexican Americans. Epidemiology. 2003; 14:612–616. [PubMed: 14501277]
- 214. Vajda FJ, O'Brien TJ, Graham JE, Lander CM, Eadie MJ. Dose dependence of fetal malformations associated with valproate. Neurology. 2013; 81:999–1003. [PubMed: 23911758]
- 215. Lupo PJ, et al. Maternal exposure to ambient levels of benzene and neural tube defects among offspring: Texas, 1999–2004. Environ Health Perspect. 2011; 119:397–402. [PubMed: 20923742]
- 216. Padula AM, et al. The association of ambient air pollution and traffic exposures with selected congenital anomalies in the San Joaquin Valley of California. Am J Epidemiol. 2013; 177:1074– 1085. [PubMed: 23538941]
- 217. Righi E, et al. Trihalomethanes, chlorite, chlorate in drinking water and risk of congenital anomalies: a population-based case-control study in Northern Italy. Environ Res. 2012; 116:66–73. [PubMed: 22578809]
- 218. Li Z, et al. Indoor air pollution from coal combustion and the risk of neural tube defects in a rural population in Shanxi Province, China. Am J Epidemiol. 2011; 174:451–458. [PubMed: 21659350]
- Brender JD, et al. Prenatal nitrate intake from drinking water and selected birth defects in offspring of participants in the national birth defects prevention study. Environ Health Perspect. 2013; 121:1083–1089. [PubMed: 23771435]
- 220. Cordier S, et al. Congenital malformations and maternal occupational exposure to glycol ethers. Epidemiology. 1997; 8:355–363. [PubMed: 9209847]
- 221. Brender JD, Felkner M, Suarez L, Canfield MA, Henry JP. Maternal pesticide exposure and neural tube defects in Mexican Americans. Ann Epidemiol. 2010; 20:16–22. [PubMed: 20006272]
- 222. Yang W, et al. Residential agricultural pesticide exposures and risk of neural tube defects and orofacial clefts among offspring in the San Joaquin Valley of California. Am J Epidemiol. 2014; 179:740–748. [PubMed: 24553680]
- 223. Ren A, et al. Association of selected persistent organic pollutants in the placenta with the risk of neural tube defects. Proc Natl Acad Sci USA. 2011; 138:12770–12775. [PubMed: 21768370]
- 224. Hutchins GM, et al. Acquired spinal cord injury in human fetuses with myelomeningocele. Pediatr Pathol Lab Med. 1996; 16:701–712. [PubMed: 9025869]
- 225. Korenromp MJ, Van Gool JD, Bruinese HW, Kriek R. Early fetal leg movements in myelomeningocele. Lancet. 1986; 327:917–918. [PubMed: 2870386]
- 226. Sival DA, et al. Perinatal motor behaviour and neurological outcome in spina bifida aperta. Early Hum Dev. 1997; 50:27–37. [PubMed: 9467691]
- 227. Duckworth T, Sharrard WJ, Lister J, Seymour N. Hemimyelocele. Dev Med Child Neurol. 1968; 10:69–75. (Suppl. 16). [PubMed: 5643347]
- 228. Meuli M, et al. In utero surgery rescues neurological function at birth in sheep with spina bifida. Nat Med. 1995; 1:342–347. *This investigation in sheep fetuses shows that amniotic fluid exposure accounts for the neural tissue destruction in the sheep model of spina bifida and that timely in utero repair of myelomeningocele lesions might rescue neurological function in humans.* [PubMed: 7585064]

- 229. Drewek MJ, Bruner JP, Whetsell WO, Tulipan N. Quantitative analysis of the toxicity of human amniotic fluid to cultured rat spinal cord. Pediatr Neurosurg. 1997; 27:190–193. [PubMed: 9577972]
- 230. Campbell J, Gilbert WM, Nicolaides KH, Campbell S. Ultrasound screening for spina bifida: cranial and cerebellar signs in a high-risk population. Obstet Gynecol. 1987; 70:247–250. [PubMed: 3299184]
- 231. Smith NC, Hau C. A six year study of the antenatal detection of fetal abnormality in six Scottish health boards. Br J Obstet Gynaecol. 1999; 106:206–212. [PubMed: 10426638]
- 232. Boyd PA, Chamberlain P, Hicks NR. 6-year experience of prenatal diagnosis in an unselected population in Oxford, UK. Lancet. 1998; 352:1577–1581. [PubMed: 9843102]
- 233. Shirley IM, Bottomley F, Robinson VP. Routine radiographer screening for fetal abnormalities by ultrasound in an unselected low risk population. Br J Radiol. 1992; 65:564–569. [PubMed: 1515891]
- 234. Chitty LS, Hunt GH, Moore J, Lobb MO. Effectiveness of routine ultrasonography in detecting fetal structural abnormalities in a low risk population. Br Med J. 1991; 303:1165–1169. [PubMed: 1747613]
- 235. Luck CA. Value of routine ultrasound scanning at 19 weeks: a four year study of 8849 deliveries. Br Med J. 1992; 304:1474–1478. [PubMed: 1611369]
- 236. Papp Z, et al. Impact of prenatal mid-trimester screening on the prevalence of fetal structural anomalies: a prospective epidemiological study. Ultrasound Obstet Gynecol. 1995; 6:320–326. [PubMed: 8590201]

Box 1	
	Potential risk factors for neural tube defects
Mater	mal nutrition
	Alcohol use198
	Caffeine use199
	Low folate intake200
	Low dietary quality201
	Elevated glycaemic load or index202
	Low methionine intake203
	Low serum choline level204
	Low serum vitamin B12 level205
	Low vitamin C level206
	Low zinc intake207
Other	maternal factors
	Smoking198
	Hyperthermia208
	Low socio-economic status209
	Maternal infections and illnesses210
	Pregestational insulin-dependent diabetes211
	Pregestational obesity17
	Psychosocial stress212,213
	Valproic acid use214
Envir	onmental factors
	Ambient air pollution215,216
	Disinfectant by-products in drinking water217
	Indoor air pollution218
	Nitrate-related compounds219
	Organic solvents220
	Pesticides221,222
	Polycyclic aromatic hydrocarbons223

Box 2 Evidence for progressive injury of the exposed spinal cord *in utero*

- Pathological examination of the spinal cords of stillborn human fetuses with myelomeningocele demonstrate varying degrees of neural tissue loss at the site of the defect, but normal-appearing dorsal and ventral horns proximal of the lesion1,224.
- Serial sonographic observations of human fetuses with myelomeningocele show progressive deterioration of leg movements during gestation225,226.
 - In hemimyelocele, half of the dysraphic spinal cord is devoid of dura and openly exposed to the intrauterine environment; the corresponding lower extremity shows impaired function, whereas function is normal or only mildly diminished in the extremity connected to the covered part of the spinal cord227.
- In animal models, staged series of fetuses with myelomeningocele have demonstrated gain of neurological function even after the lesion has formed, followed by loss of this function. This finding correlates with a progressive loss of spinal cord tissue integrity21,228.
 - Human amniotic fluid develops a sudden toxicity at 34-weeks' gestation, as judged by cell death in organotypic cultures of rat spinal cord229.

Box 3	
	Surgical treatments for myelomeningocele
•	Choroid plexus coagulation: the cerebrospinal fluid (CSF)-producing choroid plexus is coagulated endoscopically to prevent further CSF production, which otherwise exacerbates the hydrocephalus.
•	Ventriculoperitoneal shunt: a shunt is inserted to drain CSF from the brain ventricles into the peritoneal cavity.
•	Ventriculostomy: a small perforation is made in the thinned floor of the third ventricle, allowing movement of CSF out of the blocked ventricular system and into an adjacent space that is normally filled with CSF.

	sion and exclusion criteria for fetal repair of myelomeningocele
Inclusi	ion criteria
•	Maternal age of at least 18 years
•	Gestational age at randomization of between 19 weeks 0 days and 2 weeks 6 days
•	Normal karyotype
•	S1-level lesion or higher
•	Confirmed hindbrain herniation on prenatal ultrasound and MRI
Exclus	ion criteria
•	Multiple-gestation pregnancy*
•	Additional fetal anomalies unrelated to spina bifida*
•	Fetal kyphosis 30 degrees*
•	Placenta previa*
•	Incompetent and/or short (<20 mm on ultrasonographic scan) cerviz
•	History of spontaneous early birth (singleton delivery at <37 weeks gestation) ‡
•	Maternal-fetal rhesus group isoimmunization‡
•	Insulin-dependent pregestational diabetes‡
•	Obesity defined by a body mass index of 35 ⁺
•	Positive for HIV, hepatitis B virus or hepatitis C virus‡
•	Uterine anomaly‡
•	Another serious maternal medical condition [‡]
•	Psychosocial limitations‡
•	Lack of support [‡]
•	Inability to comply with travel and follow-up‡
etal or pr	regnancy-related factor.

^{*}Fetal or pregnancy-related factor. *Maternal factor114.

Nat Rev Dis Primers. Author manuscript; available in PMC 2016 June 08.

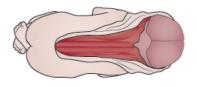

Craniorachischisis Completely open brain and spinal cord

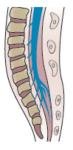

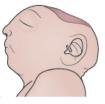

Anencephaly Open brain and lack of skull vault

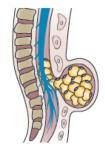

Closed spinal dysraphism

Deficiency of at least two vertebral

Encephalocele Herniation of the meninges

(and brain)

20

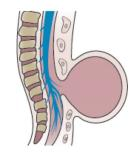

Meningocele

Protrusion of the meninges (filled with CSF)

through a defect in the skull or spine

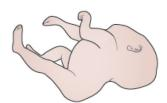

Iniencephaly Occipital skull and spine defects with extreme retroflexion of the head

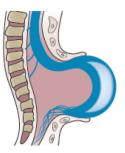

Myelomeningocele Open spinal cord (with a meningeal cyst)

Spina bifida occulta Closed asymptomatic NTD in which some of the vertebrae are not completely closed

letely closed arches, here covered with a lipoma

Figure 1. Overview of neural tube defects. Schematic representation of several neural tube defects (NTDs). Spina bifida occulta is found in up to 10% of people and usually occurs in the low spinal region. Closed spinal dysraphism has many variants, including lipomyelomeningocele, low-lying conus and thickened filum terminale. CSF, cerebrospinal fluid.

Closing neural groove

Open

spina bifida after failed

closure

Primary neurulation, days 22 - 26

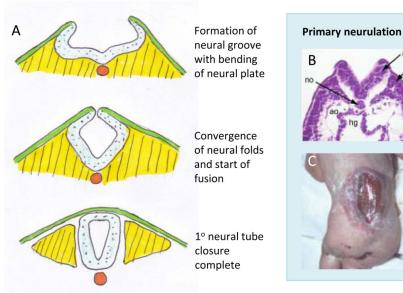

Secondary neurulation, days 20 - 40

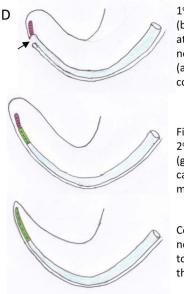

1° neural tube (blue) completed at the caudal neuropore (arrow); medullary cord (red) appears

First formation of 2° neural tube (green) by canalisation of medullary cord

Completion of 2° neurulation prior to regression of the tail

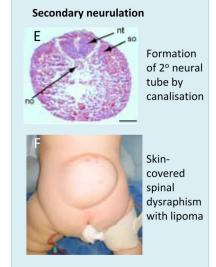

Figure 2. Neurulation and the origin of open and closed spinal bifida.

(a) Schematic transverse sections showing the process of primary neurulation, which involves bending of the neural plate, convergence of the neural folds and closure of the neural tube.

(**b**) A histological section through the open spinal neural folds of an unaffected human embryo (Carnegie stage 12, 26 days post-fertilization), showing the closing neural tube during primary neuralation.

(c) Failure of the neural groove to close in the low spinal region in the fourth week after fertilization leads to myelomeningocele (also termed open spina bifida).

(d) Schematic sagittal sections showing the process of secondary neurulation, which involves condensation of the caudal eminence, followed by the formation of the lumen (canalization), completion of secondary neurulation and regression of the tail. This process finalizes in the sixth week after fertilization.

(e) A histological section through an unaffected human embryo (Carnegie stage 13, 30 days post-fertilization), showing formation of the secondary neural tube (nt) through canalization.
(f) Failure of the secondary neural tube to separate from non-neural tissues (tethering) leads to closed spinal dysraphism, in this case with massive lipoma. no, notochord; np, neural plate; so, somite.

Copp et al.

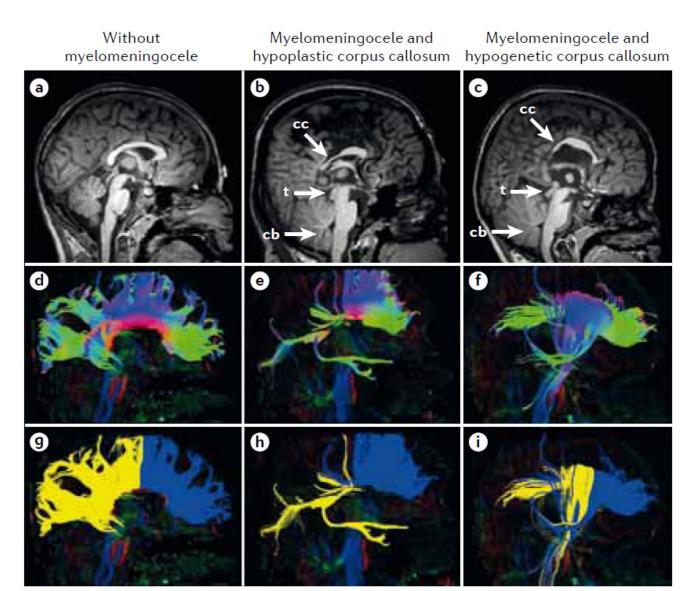

Figure 3. MRI appearance of brain dysmorphology in myelomeningocele.

Mid-sagittal MRI images of a typically developing child (parts **a**, **d** and **g**), a child with myelomeningocele and a hypoplastic corpus callosum (parts **b**, **e** and **h**) and a child with myelomeningocele and a hypogenetic corpus callosum (parts **c**, **f** and **i**). T1-weighted MRI images (parts **a**–**c**) that reveal a downward shift of the cerebellum (cb) in the children with spina bifida, representing the Chiari II malformation. Also note the tectal beaking (t) and the structural abnormalities in the corpus callosum (cc). Diffusion imaging tractography (parts **d**–**i**) showing connectivity emanating from the corpus callosum. This connectivity is divided into anterior (frontal; blue) and posterior (yellow) segments (parts **g**–**i**). Note the relative preservation of frontal connectivity in the individuals with spina bifida. There is a greater and more aberrant pattern of connectivity of Houston, Texas, USA) and J. Juranek (University of Texas Health Science Center at Houston, USA).

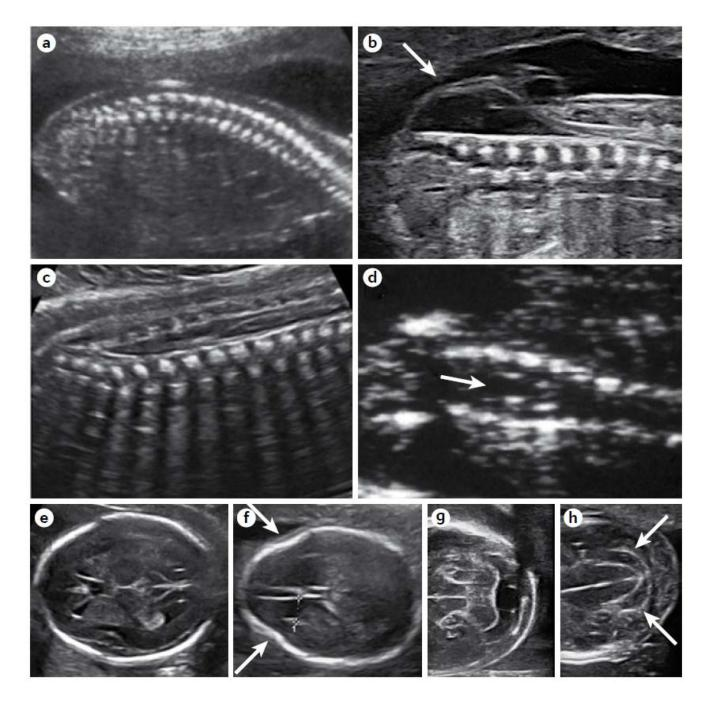

Figure 4. Myelomeningocele and associated cranial signs on ultrasonography.

Diagnostic ultrasonography images of normally developing fetuses and fetuses with myelomeningocele. Compared with the regular, parallel vertebrae covered with skin in a normal fetus (part **a**), the spine is protruding from the vertebral column in myelomeningocele (arrow, part **b**). The low spinal view of a normal fetus (part **c**) shows the cauda equina within the vertebral canal, whereas in spina bifida, a protruding meningeal cyst is visible (arrow, part **d**). In a typically developing fetus, the skull has a regular, smooth frontal appearance (part **e**). By contrast, cranial signs that accompany myelomeningocele

include the lemon sign, which is due to scalloping of the frontal bones (arrows, part \mathbf{f}). Of note, the size of the anterior horn is also marked in part \mathbf{f} . Compared with the dumb-bell shape of the unaffected fetal cerebellum (part \mathbf{g}), the banana sign seen in myelomenigocele is characterized by a convex-shaped cerebellum (arrows, part \mathbf{h}).

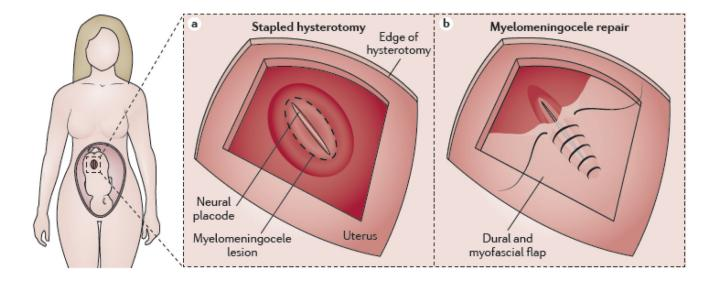

Figure 5. Fetal surgery for spina bifida.

When a human fetus with spina bifida reaches 22 weeks of gestation, the mother and fetus can undergo surgery to repair the fetal spinal lesion. First, a hysterotomy is made in the mother by a uterine stapler, exposing the myelomeningocele lesion and neural placode (part **a**). This is followed by closure of the myelomeningocele lesion using a dural and myofascial flap (part **b**).

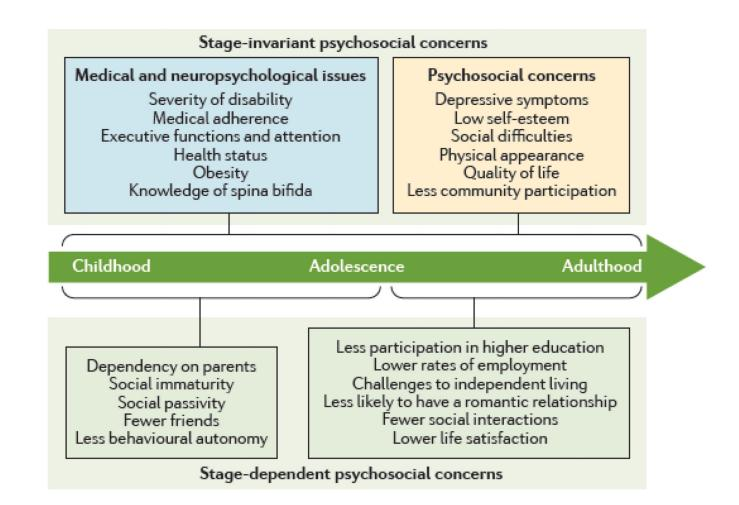

Figure 6. Quality-of-life concerns across developmental stages in patients with spina bifida. Schematic representation of the main quality-of-life concerns for individuals with spina bifida.

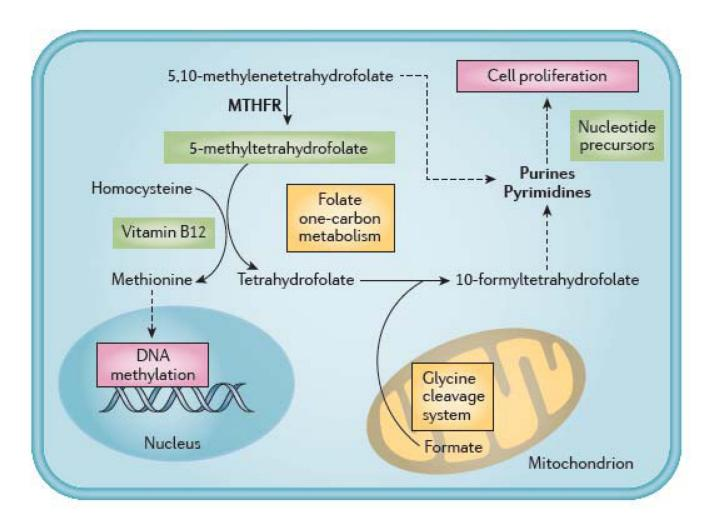

Figure 7. Folate metabolism and possible interventions.

Maternal supplementation with folic acid prevents many cases of spina bifida, most probably through its regulation of epigenetic modifications (methylation) and/or cell proliferation (through a role in the synthesis of purines and pyrimidines) in the embryo, although the exact mechanism is incompletely understood. However, defects in enzymes involved in these pathways might mean that folic acid supplementation alone is inadequate and point to the need to supplement with other metabolites (green boxes). Thus far, mutations in the genes encoding several enzymes involved in the folate one-carbon metabolism pathway (especially in the gene encoding 5,10-methylenetetrahydrofolate reductase (MTHFR); maternal and fetal mutations) and the glycine cleavage system (which produces formate in the mitochondria; fetal mutations only) have been definitively associated with increased risk of spina bifida. Solid arrows indicate the key metabolic reactions. Dashed arrows indicate metabolic pathways that involve multiple reactions.

Table 1

Modal cognitive strengths and weaknesses in spina bifida

Mode	Strengths in associative processing	Weaknesses in assembled processing
Perception	Categories and faces	Representations
Language	Vocabulary and grammar	Constructing meaning
Reading	Decoding	Comprehension
Mathematics	Number facts	Algorithms
Behaviour	Sociability	Adaptation

Table 2
Detection rate of cranial markers of spina bifida by ultrasonography

	Abnormality			
Study	Lemon sign	Small, banana-shaped cerebellum	Ventriculomegaly	Microcephaly
Nicolaides et al.73	100% (<i>n</i> = 54)	95% (<i>n</i> = 21)	62% (<i>n</i> = 70)	86% (<i>n</i> = 66)
Campbell et al.230	100% ($n = 26$)	95% (<i>n</i> = 26)	65% (<i>n</i> = 26)	54% ($n = 26$)
Nyberg et al.74	93% (<i>n</i> = 14)	NR	NR	NR
Thiagarajah <i>et al</i> .76	100% (<i>n</i> = 16)	100% (<i>n</i> = 16)	69% (<i>n</i> = 16)	63% (<i>n</i> = 16)
Van den Hof et al.79	98% (<i>n</i> = 107)	96% (<i>n</i> = 107)	NR	NR
Bahlmann et al.77	88.6% (<i>n</i> = 588)	97% (<i>n</i> = 588)	46% (<i>n</i> = 588)	70% (<i>n</i> = 588)
Total	91% (<i>n</i> = 815)	97% (<i>n</i> = 758)	49% (<i>n</i> = 700)	71% (<i>n</i> = 696

NR, not reported.

*Percentage of abnormalities detected per total number (n) of fetuses with spina bifida.

	Table 3		
Detection of spina	bifida at the time of a routine ultrasonograpy		

Study	Study period	Location	Spinal abnormalities [*]
Smith and Hau231	1989–1994	Scotland	92% (<i>n</i> = 87)
Boyd et al.232	1991–1996	Oxford, UK	98% (<i>n</i> = 46)
Shirley et al.233	1986	Hillingdon, UK	100% (<i>n</i> = 3)
Chitty et al.234	1988–1989	Luton, UK	100% (<i>n</i> = 5)
Luck235	1988–1991	Ascot, UK	100% (<i>n</i> = 2)
Papp et al.236	1988–1990	Hungary	91% (<i>n</i> = 44)
Total	NA	NA	94% (<i>n</i> = 187)

NA, not applicable.

* Percentage of spinal abnormalities detected per total number (n) of fetuses with spina bifida